

SARS-CoV-2 Infection in an Adolescent With X-linked Agammaglobulinemia

Noella Maria Delia Pereira, DNB, PG Dip PID,* Paul T. Heath, FRCPCH,*
Katja Doerholt, MRCPCH, MSc,*† Andres Fernando Almario-Hernandez, MD, MSc,‡
Clare Gilmour, MSc,§ and Simon B. Drysdale, FRCPCH, PhD*

Abstract: We present a case of a 17-year-old boy with X-linked agammaglobulinemia who had mild disease when initially infected with SARS-CoV-2 but after recovering from acute infection developed fevers and a raised erythrocyte sedimentation rate that persisted for several weeks without any ongoing respiratory symptoms. Multiple nasopharyngeal swabs were found to be negative for SARS-CoV-2 during the febrile period, but typical changes of COVID-19 on high resolution CT chest scan led to the detection of SARS-CoV-2 on RT-PCR in a sample from a bronchoalveolar lavage. His fevers completely resolved after a 5-day course of remdesivir.

Key Words: X-linked agammaglobulinemia, COVID-19

(*Pediatr Infect Dis J* 2021;40:e472–e474)

There are limited data on patients, including children, with immunodeficiency and SARS-CoV-2 infection. Children with X-linked agammaglobulinemia have been found to have prolonged shedding of the virus.¹ The use of chest CT to identify typical changes in COVID-19 and bronchoalveolar lavage are important in the management of the illness in adults, especially when nasopharyngeal samples have tested negative.² We present a case of an adolescent with X-linked agammaglobulinemia who developed SARS-CoV-2 infection requiring the use of both investigations to make the diagnosis and whose symptoms subsequently resolved with the use of a course of remdesivir.

CASE REPORT

A 17-year-old boy with X-linked agammaglobulinemia (XLA) presented to our hospital with persistent fever 4 weeks after testing positive for SARS-CoV-2. He had been diagnosed with XLA in the first year of life and was on regular subcutaneous immunoglobulin (SCIG) with stable IgG levels. He had been well up to this point with no significant infections or chronic respiratory symptoms of note. He had tested positive in the community

for SARS-CoV-2 by RT-PCR on a nasopharyngeal sample 4 weeks before the current presentation. He was tested having developed a cough and fever, but his symptoms had spontaneously completely resolved within a week.

He presented to our hospital 18 days after his symptoms from COVID-19 had resolved due to a history of a new fever for 9 days and was admitted to hospital for evaluation and treatment. He had no cough, shortness of breath, malaise or lethargy. The fever was intermittent and he was well during the interfebrile period. His other observations were normal including oxygen saturation of 97% in air. On examination, his weight was 57.75 kg (9th–25th centile) and height 165.5 cm (2nd–9th centile), BMI was 20.22 kg/m² (50th–75th centile). He looked well and his general systemic examination did not reveal any abnormal findings including a normal respiratory examination.

Investigations are shown in Figure 1. Of note, testing for SARS-CoV-2 on nasopharyngeal swabs was negative on 5 occasions during the illness (also negative for other common respiratory viruses and bacteria, eg, pertussis and mycoplasma), and the only positive microbiology result was a urine culture taken at presentation which grew *Klebsiella* species. Chest radiograph was normal.

He was initially treated with 2 courses each of IV Ceftriaxone and oral Co-amoxiclav due to a suspected urinary tract infection in view of the positive urine culture. Subsequent urine cultures were negative. After the initial course of intravenous antibiotic, he became afebrile for 3 days but then the fever recurred. He was subsequently reviewed as a day case on several occasions as he was well and had no other symptoms besides fever. His C-reactive protein improved slightly (Fig. 1), but the febrile episodes continued for 5 weeks. He also received intravenous immunoglobulin (IVIG) (in place of his usual SCIG replacement) on 2 occasions while in hospital due to the family's reluctance to give SCIG at home while febrile.

Due to the ongoing fever he had, an HRCT chest was done, which showed ground glass patchy appearances in both lower lobes suggestive of COVID-19 pneumonia but no signs of bronchiectasis (Fig. 2).

His did not show SARS-CoV-2 antibodies in serum. However, fluid taken from a bronchoalveolar lavage detected SARS-CoV-2 using the BioFire FilmArray (we did not have a cycle threshold value).

He was given a 5-day course of IV Remdesivir; 200 mg on day 1, 100 mg on days 2–5, became afebrile shortly after starting it, and his inflammatory markers normalized (Fig. 1). He was discharged on completing the course of remdesivir and at 6 months follow-up remains clinically well.

DISCUSSION

In our immunocompromised patient, a past infection with SARS-CoV-2 made us suspect the possibility of persistent infection despite testing negative on nasopharyngeal swabs on several occasions. HRCT chest showed typical findings of COVID pneumonia, despite a normal chest radiograph, and testing of bronchoalveolar fluid confirmed the presence of SARS-CoV-2 virus in the lung.

Accepted for publication September 14, 2021

From the *Paediatric Infectious Diseases; †HIV; ‡Paediatric Respiratory Medicine; and §Paediatric Immunology, St George's University Hospitals NHS Foundation Trust, Tooting, London, United Kingdom.

The authors have no funding or conflicts of interest to disclose.

All authors were involved in patient management, preparation of manuscript and approving the final version.

Consent: Patient's and parent's written consent were taken for publication.

Address for correspondence: Noella Maria Delia Pereira, DNB, PG Dip PID, Department of Paediatric Infectious Diseases, St George's University Hospitals NHS Foundation Trust, 5th floor, Lanesborough Wing, Tooting, London SW17 0QT, United Kingdom. E-mail: noella_pereira@yahoo.com.

Copyright © 2021 The Author(s). Published by Wolters Kluwer Health, Inc. This is an open-access article distributed under the terms of the Creative Commons Attribution-Non Commercial-No Derivatives License 4.0 (CCBY-NC-ND), where it is permissible to download and share the work provided it is properly cited. The work cannot be changed in any way or used commercially without permission from the journal.

ISSN: 0891-3668/21/4012-e472

DOI: 10.1097/INF.0000000000003360

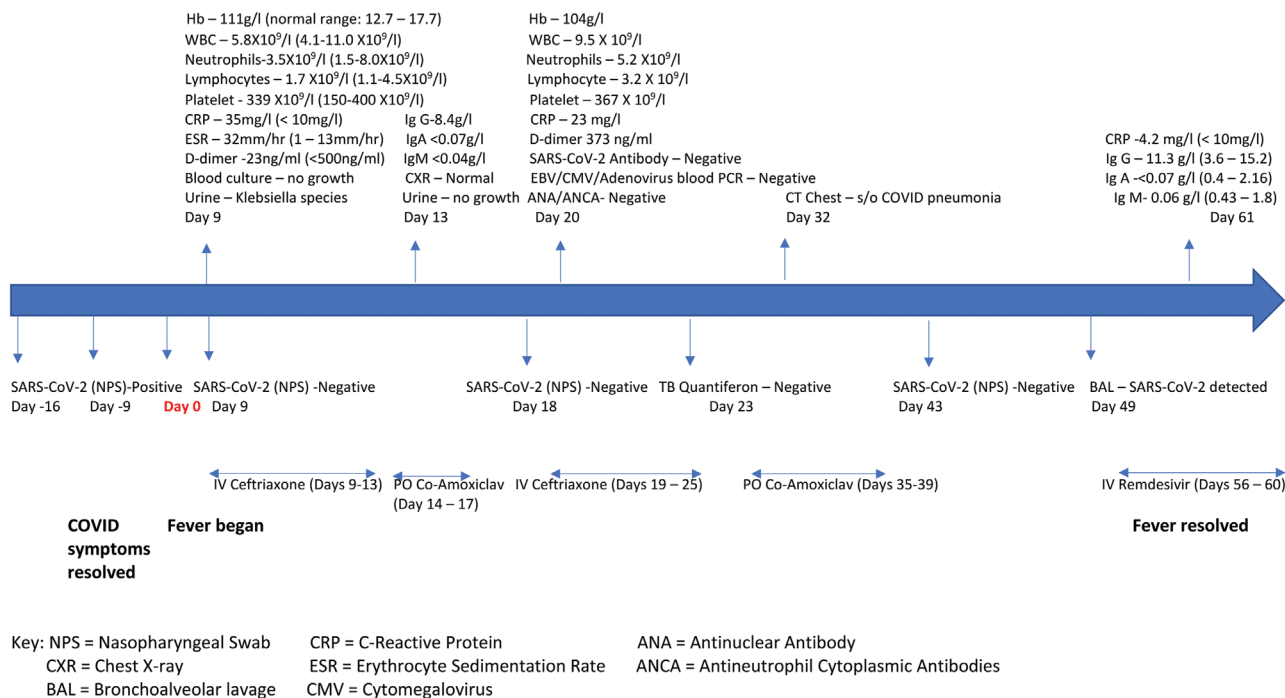

FIGURE 1. Timeline for investigations and treatments. ANA, antinuclear antibody; ANCA, antineutrophil cytoplasmic antibodies; BAL, bronchoalveolar lavage; CMV, cytomegalovirus; CRP, C-reactive protein; CXR, chest radiograph; ESR, erythrocyte sedimentation rate; NPS, nasopharyngeal swab.



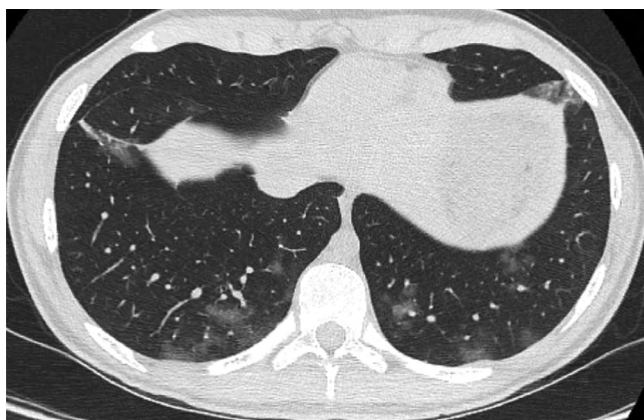

FIGURE 2. Chest CT scan showing subpleural patchy ground glass opacification, predominantly affecting the lower lobes. No bronchiectasis seen. CT, computerized tomography; HRCT, high resolution computerized tomography.

A study by Patrucco et al³ demonstrated that bronchoscopy helped detect SARS-CoV-2 in 76% of adult patients despite at least 2 negative nasopharyngeal swabs. Those suspected to have SARS-CoV-2 had a higher number of abnormalities noted on CT scan compared with those without infection. This study complements a case series⁴ highlighting the usefulness of CT scanning and bronchoalveolar lavage in making the diagnosis of COVID-19 in patients when routine imaging (chest radiograph) and virology testing (nasopharyngeal swabs) are negative.

Several case reports of SARS-CoV-2 infection in adults with X-linked agammaglobulinemia have been published in the

literature. An adult from the United Kingdom developed persistent SARS-CoV-2 infection (or reinfection) and had negative SARS-CoV-2 antibodies.⁵ Another small case series showed 2 adults with X-linked agammaglobulinemia and SARS-CoV-2 pneumonia improved after receiving experimental treatments (subsequently shown to not be effective for treatment for SARS-CoV-2) used early in the COVID pandemic along with immunoglobulin infusions.^{6,7} On the other hand, one patient recovered with IV antibiotic and regular IVIG only.⁸ Five patients with X-linked agammaglobulinemia have been reported to be infected with SARS-CoV-2 virus and recovered after receiving convalescent plasma, one of whom, also received a course of remdesivir.⁹⁻¹³ Three of them had CT chest findings suggestive COVID-19; however, bronchoalveolar lavage was not performed as nasopharyngeal swabs were positive for SARS-CoV-2.^{9,12,13} Two more patients have been reported to demonstrate prolonged shedding of SARS-CoV-2 virus ranging from 3 to 7 weeks, a feature seen commonly in patients with primary immunodeficiency.^{7,10} Another case series reported 6 patients with X-linked agammaglobulinemia who had asymptomatic or mild SARS-CoV-2 infection and who promptly recovered without any specific treatment.¹⁴ Patients with X-linked agammaglobulinemia may have milder infection because of amelioration of the cytokine storm due to impaired IL-6, IL-12 and TNF- α production and STAT1/3 upregulation through the Toll-like receptor 9 pathway.¹⁴⁻¹⁶

Another child with primary immunodeficiency with STAT 1 GOF on an immunomodulator as well as regular IVIG recovered with no additional treatment suggesting a possible role played by immunomodulatory drugs.¹⁷ However, our patient continued to have fever despite receiving 2 doses of IVIG and only recovered after initiation of a course of Remdesivir. It is possible either or both of these interventions may have helped resolve his symptoms.

These cases demonstrate that patients with XLA may take a prolonged period to clear the virus and they can develop resurgence of symptoms after an initial improvement, although generally the infection seems to be relatively mild. If they are found to be negative for SARS-CoV-2 on nasopharyngeal swab but there is still a clinical concern SARS-CoV-2 infection may be present, consideration should be given to doing a chest CT scan and bronchoalveolar lavage. There is no clear evidence for treatment regimens but as with our case, immunoglobulin replacement should be optimized and consideration given to remdesivir in cases who are not improving or deteriorate.

CONCLUSION

We conclude that the identification of SARS-CoV-2 virus from bronchoalveolar lavage fluid as well as a diagnostic chest CT scan may be helpful to identify SARS-CoV-2 infection in symptomatic patients with X-linked agammaglobulinemia with negative nasopharyngeal swabs and a normal chest radiograph. Remdesivir may be an appropriate treatment for patients who do not improve or deteriorate.

REFERENCES

- Al Yazidi LS, Al Rawahi H, Al Busaidi I, et al. COVID-19 and primary immunodeficiency: one-year experience. *J Paediatr Child Health*. 2021;57:594.
- Little BP. False-negative nasopharyngeal swabs and positive bronchoalveolar lavage: implications for chest CT in diagnosis of COVID-19 pneumonia. *Radiology*. 2021;298:E160–E161.
- Patrucco F, Albera C, Bellocchia M, et al. SARS-CoV-2 detection on bronchoalveolar lavage: an Italian multicenter experience. *Respiration*. 2020;99:970–978.
- Jin H, Reed JC, Liu STH, et al; Mount Sinai Health System Convalescent Plasma Team. Three patients with X-linked agammaglobulinemia hospitalized for COVID-19 improved with convalescent plasma. *J Allergy Clin Immunol Pract*. 2020;8:3594–3596.e3.
- Loh SY, Bassett J, Hoodless EJ, et al. Possible COVID-19 reinfection in a patient with X-linked agammaglobulinemia. *BMJ Case Rep*. 2021;14:e240765.
- Soresina A, Moratto D, Chiarini M, et al. Two X-linked agammaglobulinemia patients develop pneumonia as COVID-19 manifestation but recover. *Pediatr Allergy Immunol*. 2020;31:565–569.
- Devassikutty FM, Jain A, Edavazhippurath A, et al. X-Linked agammaglobulinemia and COVID-19: two case reports and review of literature. *Pediatr Allergy Immunol Pulmonol*. 2021;34:115–118.
- Almontasheri A, Al-Husayni F, Alsuraihi AK, et al. The clinical course of COVID-19 pneumonia in a 19-year-old man on intravenous immunoglobulin replacement therapy for X-linked agammaglobulinemia. *Am J Case Rep*. 2021;22:e929447.
- Iaboni A, Wong N, Betschel SD. A patient with X-linked agammaglobulinemia and COVID-19 infection treated with remdesivir and convalescent plasma. *J Clin Immunol*. 2021;6:1–3.
- Guetl K, Moazed-Fuerst F, Roskopf K, et al. SARS-CoV-2 positive virus culture 7 weeks after onset of COVID-19 in an immunocompromised patient suffering from X chromosome-linked agammaglobulinemia. *J Infect*. 2021;82:414–451.
- Hovey JG, Tolbert D, Howell D. Burton's agammaglobulinemia and COVID-19. *Cureus*. 2020;12:e11701.
- Milošević I, Jovanović J, Stevanović O. Atypical course of COVID-19 in patient with Bruton agammaglobulinemia. *J Infect Dev Ctries*. 2020;14:1248–1251.
- Mira E, Yarce OA, Ortega C, et al. Rapid recovery of a SARS-CoV-2-infected X-linked agammaglobulinemia patient after infusion of COVID-19 convalescent plasma. *J Allergy Clin Immunol Pract*. 2020;8:2793–2795.
- Meyts I, Buccioli G, Quinti I, et al; IUIS Committee of Inborn Errors of Immunity. Coronavirus disease 2019 in patients with inborn errors of immunity: an international study. *J Allergy Clin Immunol*. 2021;147:520–531.
- Marcus N, Frizinsky S, Hagin D, et al. Minor clinical impact of COVID-19 pandemic on patients with primary immunodeficiency in Israel. *Front Immunol*. 2020;11:614086.
- Lougaris V, Baronio M, Vitali M, et al. Bruton tyrosine kinase mediates TLR9-dependent human dendritic cell activation. *J Allergy Clin Immunol*. 2014;133:1644–50.e4.
- Guisado Hernández P, Blanco Lobo P, Villaoslada I, et al. SARS-CoV-2 infection in a pediatrics STAT1 GOF patient under Ruxolitinib therapy—a matter of balance? *J Clin Immunol*. 2021;41:1502–1506.