Further supporting evidence for REEP1 phenotypic and allelic heterogeneity

Reza Maroofian, PhD,* Mahdiyeh Behnam, MD, PhD,* Rauan Kaiyrzhanov, MD, Vincenzo Salpietro, MD, Mansour Salehi, PhD, and Henry Houlden, MD, PhD

Neurol Genet 2019;5:e379. doi:10.1212/NXG.000000000000379

Correspondence Dr. Kaivrzhanov

rauan.kaiyrzhanov.14@ucl.ac.uk

MORE ONLINE

Video

Heterozygous mutations in REEP1 (MIM #609139) encoding the receptor expressionenhancing protein 1 (REEP1) are a well-recognized and relatively frequent cause of autosomal dominant hereditary spastic paraplegia (HSP), SPG31. REEP1 localizes in the mitochondria and endoplasmic reticulum (ER) and facilitates ER-mitochondria interactions.² In addition to the HSP phenotype, REEP1 has been associated with an autosomal dominant spinal type of Charcot-Marie-Tooth disease in 2 families.³ More recently, a patient with homozygous REEP1 mutation with a much more severe phenotype akin to spinal muscular atrophy with respiratory distress type 1 (SMARD1) was reported. In this report, we present a patient with a homozygous mutation in REEP1 manifesting a severe congenital distal spinal muscular atrophy (SMA) with diaphragmatic paralysis, expanding the phenotype from mild autosomal dominant HSP through to severe recessive distal SMA pattern.

Clinical report

The proband is a 14-year-old girl who is the product of a normal full-term pregnancy. Her parents are healthy first-cousin Iranians in their mid-thirties. At birth, she presented with proximal and distal muscle weakness in all the limbs with flexion contractures at the knees and elbows, foot drop, and progressive wrist drop (figure 1, B-F, Video 1). She could crawl, hold her head erect at normal age, and sit at the age of 5 months. Afterward, there has been a marked regression in neurologic development, resulting in permanent inability to stand up and/or walk and in severe recurrent contractions in hands and feet despite surgery being started from the age of 2.5 years. She developed progressive muscular atrophy starting from the lower limbs and progressing to the upper limbs. At the age of 3 years, she was diagnosed with diaphragmatic palsy, resulting in feverassociated breathing difficulties. She was also diagnosed with esophageal sphincter palsy, which was corrected by surgery. Her cognition and speech are preserved, and she does not have visual or hearing impairment.

On neurologic examination, she had marked plantar flexion contractures in the ankles and flexion contractions in the wrists, brisk deep tendon reflexes in the knees, absent Achilles reflex, no Babinski sign, and normal reflexes in the upper limbs. There was low muscle tone and wasting in the limbs. Neurophysiology studies showed signs of severe sensory and moderate motor axonal degeneration, fibrillations, and marked reduction in the motor unit interference pattern with an increase in amplitude and duration of motor unit action potentials in the right and left tibialis anterior muscles. The latter change was also observed to a lesser degree in the right biceps and left deltoid. Sural nerve biopsy was compatible with chronic demyelinating neuropathy with secondary focal axonal and nerve fibers loss. Brain MRI was unremarkable. Dosage and Sanger sequencing of the SMN1 gene was performed and resulted negative. The clinical diagnosis of distal SMA with diaphragmatic paralysis was made. Single-nucleotide polymorphism array

From the Department of Neuromuscular Disorders Institute of Neurology (R.M., R.K., V.S., H.H.), University College London, Queen Square; and Medical Genetics Laboratory of Genome (M.B., M.S.), Isfahan, Iran.

Go to Neurology.org/NG for full disclosures. Funding information is provided at the end of the article.

^{*}These authors contributed equally to the manuscript.

The Article Processing Charge was funded by Wellcome Trust and MRC UK.

This is an open access article distributed under the terms of the Creative Commons Attribution License 4.0 (CC BY), which permits unrestricted use, distribution, and reproduction in any medium, provided the original work is properly cited.

Figure Clinical images and molecular genetic findings of the case

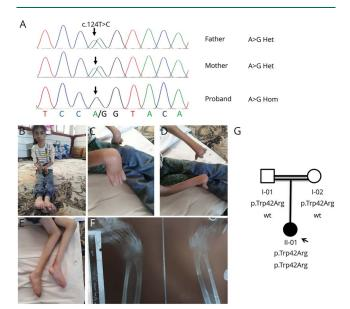

(A) DNA chromatograms. The top row is a sequence from the father, the middle row is from the mother, and the bottom row is from the proband. The blue arrow points at A > G substitution, which is heterozygous in the parents and homozygous in the proband. (B–E) Distal and proximal arthrogryposis. Wasted limb muscles. (F) X-ray of the arms. Deformity of the middle phalanges and lateroflexion of the hand. (G) Family tree.

genotyping in combination with exome sequencing revealed a homozygous pathogenic missense variant in *REEP1* (NM_022912: c.124T > C; p.Trp42Arg) within a 59 Mb homozygosity region (figure1A).

Discussion

The p.Trp42Arg *REEP1* variant has been previously reported as pathogenic in autosomal dominant hereditary spastic paraplegia.⁵ The mutation leads to haploinsufficiency and interferes with the integrity of the N-terminus of REEP1 and impairs normal ER targeting and shaping.⁶ It has been speculated in a *Drosophila* model that *REEP1*-associated disorders could be ER stress diseases expressing variable phenotypes depending on the type of impaired function in the ER.⁴ Furthermore, REEP1 could have a direct role in the control of mitochondrial network morphology through interaction with the crucial protein involved in mitochondrial fission, named DRP1. It has been shown that important alterations take place in the mitochondrial morphology in the primary fibroblasts of patients with REEP1 HSP compared with control cells.⁷

To date, only 1 homozygous mutation has been reported in *REEP1*; this affects a splice donor site (p.Phe62Lysfs23*) and was found in a Lebanese patient presenting with a SMARD1-like phenotype which included distal arthrogryposis, congenital axonal neuropathy, hyperreflexia, and respiratory distress, but without any cognitive or language impairment.⁴ Although there was a significant phenotypic overlap between this reported

individual and our patient, arthrogryposis involving proximal and distal joints was more pronounced in our patient, whereas diaphragmatic palsy seems to be more severe in the homozygous p.Phe62Lysfs23* carrier. In addition, our case adds data on peculiar electromyographic changes that were not reported in the former report. Of interest, parents were carriers of the variant in the heterozygous state, already associated with complex autosomal dominant hereditary spastic paraplegia, and neither gait problems nor family history of HSP was reported by them. REEP1 heterozygous mutations express incomplete penetrance predominantly manifesting before the age of 20 years or after the age of 30 years.8 Unfortunately, the parents did not have neurologic and electrophysiologic examinations to exclude the subclinical or mild forms of HSP. The incomplete penetrance of the p.Trp42Arg variant in the heterozygous state could be explained by the effects of modifying genes and stochastic processes during development.4

The identification of 2 different biallelic *REEP1* mutations in patients with SMARD1-like phenotypes and respiratory Distress expand the phenotypic spectrum associated to this gene and demonstrates the loss-of-function dosage effect and implications of the same allele in distinct neurologic phenotypes.

Study funding

This study was funded by Wellcome Trust and the Medical Research Council.

Disclosure

Disclosures available: Neurology.org/NG.

Publication history

Received by *Neurology: Genetics* April 8, 2019. Accepted in final form October 15, 2019.

Appendix Authors

Name	Location	Role	Contribution
Reza Maroofian, PhD	Queen Square, London, UK	Author	Designed and conceptualized the study. Analyzed NGS and SNP array data. Drafted the manuscript.
Mahdiyeh Behnam, PhD	Medical Genetics Laboratory of Genome, Isfahan, Iran	Author	Designed and conceptualized the study. Recruited and investigated the family. Validated the results of the WES. Performed and analyzed the Sanger sequencing.
Rauan Kaiyrzhanov, MD	Queen Square, London, UK	Author	Drafted the manuscript for intellectual content. Literature review and analyzed clinical and genetic data. Manuscript submission

Appendix (continued)

Name	Location	Role	Contribution
Vincenzo Salpietro, MD	Queen Square, London, UK	Author	Drafted the manuscript for intellectual content. Revised the manuscript for intellectual content
Mansour Salehi, MD	Medical Genetics Laboratory of Genome, Isfahan, Iran. Isfahan University of Medical Sciences, Isfahan, Iran	Author	Recruited, investigated, and phenotyped the family. Revised the manuscript for intellectual content
Henry Houlden, MD, PhD	Queen Square, London, UK	Author	Supervised the work and obtained funding support

References

- Züchner S, Wang G, Tran-Viet KN, et al. Mutations in the novel mitochondrial protein REEP1 cause here ditary spastic paraplegia type 31. Am J Hum Genet 2006;79: 365-369.
- Lim Y, Cho IT, Schoel LJ, Cho G, Golden JA. Hereditary spastic paraplegia-linked REEP1 modulates endoplasmic reticulum/mitochondria contacts. Ann Neurol 2015;
- Bock A, Günther S, Mohr J, et al. A nonstop variant in REEP1 causes peripheral neuropathy by unmasking a $3^{\prime} UTR\text{-encoded,}$ aggregation-inducing motif. Hum Mutat 2018;39:193-196.
- Schottmann G, Seelow D, Seifert F, et al. Recessive REEP1 mutation is associated with congenital axonal neuropathy and diaphragmatic palsy. Neurol Genet 2015;1:e32.
- Goizet C, Depienne C, Benard G, et al. REEP1 mutations in SPG31: frequency, mutational spectrum, and potential association with mitochondrial morphofunctional dysfunction. Hum Mutat 2011;32:1118-1127.
- Falk J, Rohde M, Bekhite M, et al. Functional mutation analysis provides evidence for a role of REEP1 in lipid droplet biology. Hum Mutat 2014;35:497–504.
- Lavie J, Serrat R, Bellance N, et al. Mitochondrial morphology and cellular distribution are altered in SPG31 patients and are linked to DRP1 hyperphosphorylation. Hum Mol Genet 2017;26:674-685.
- Beetz C, Schule R, Deconinck T, et al. REEP1mutation spectrum and genotype/ phenotype correlation in hereditary spastic paraplegia type 31. Brain 2008;131: 1078-1086.

Neurology® Genetics

Further supporting evidence for *REEP1* phenotypic and allelic heterogeneity

Reza Maroofian, Mahdiyeh Behnam, Rauan Kaiyrzhanov, et al. Neurol Genet 2019;5; DOI 10.1212/NXG.000000000000379

This information is current as of November 15, 2019

Updated Information & including high resolution figures, can be found at: **Services** http://ng.neurology.org/content/5/6/e379.full.html

All Genetics

References This article cites 8 articles, 1 of which you can access for free at:

http://ng.neurology.org/content/5/6/e379.full.html##ref-list-1

Subspecialty Collections This article, along with others on similar topics, appears in the

following collection(s):

http://ng.neurology.org//cgi/collection/all genetics

Spastic paraplegia

http://ng.neurology.org//cgi/collection/spastic paraplegia

Permissions & Licensing Information about reproducing this article in parts (figures, tables) or in

its entirety can be found online at:

http://ng.neurology.org/misc/about.xhtml#permissions

Reprints Information about ordering reprints can be found online:

http://ng.neurology.org/misc/addir.xhtml#reprintsus

Neurol Genet is an official journal of the American Academy of Neurology. Published since April 2015, it is an open-access, online-only, continuous publication journal. Copyright © 2019 The Author(s). Published by Wolters Kluwer Health, Inc. on behalf of the American Academy of Neurology.. All rights reserved. Online ISSN: 2376-7839.

