

Oesophageal perforation: an unexpected complication during extraction of a pacing lead. A case report

Lisa W.M. Leung*, John Gomes, Giulia Domenichini, and Mark M. Gallagher

Cardiology Clinical Academic Group, St. George's University Hospitals NHS Foundation Trust, St. George's, University of London, Blackshaw Road, London SW17 0QT, UK

Received 19 February 2018; accepted 20 January 2019; online publish-ahead-of-print 6 February 2019

Background	Peri-procedural transoesophageal echocardiography (TOE) is important in monitoring and minimizing major com- plications during pacing lead extraction. It is a widely accepted precautionary measure, especially in extractions considered to be higher risk. Pacing lead extraction may be challenging, and it is associated with significant risk of major bleeding from vascular trauma.
Case summary	We present a case of an 87-year-old woman who had an extraction of a ventricular pacing lead that had perforated to an extra-cardiac location, most likely to the left pleural space. Peri-procedural TOE was used as a precaution. The entire pacing lead was successfully extracted with gentle traction using standard equipment (mechanical technique). Extraction was followed by development of pneumomediastinum and a left pleural effusion, initially attributed to pulmonary injury from the pacing lead but which proved to be related to oesophageal injury from the TOE.
Discussion	Transoesophageal echocardiography-related complications are uncommon but should be considered in cases of unex- pected post-procedural deterioration. Clinical deterioration after a seemingly uneventful procedure should prompt a thorough case review. A systematic approach should be applied to identify the offending cause and enable corrective measures to be undertaken. This case report is an important reminder to all operators utilizing TOE for peri- procedural purposes that this precautionary measure itself also independently exposes the patient to additional risk.
Keywords	Case report • Transoesophageal echocardiography • Complication • Pacing lead extraction • Oesophageal perforation • Vascular trauma

Learning points

- Any procedural component, even if precautionary, may itself have the ability to cause harm or expose the patient to additional risk. These need to be accounted for during careful preparation and evaluation of the procedure.
- Unexpected clinical deterioration after a seemingly uneventful procedure should prompt a thorough systematic review to identify the underlying cause and facilitate appropriate treatment.
- When consenting for a procedure, all procedural aspects involved should be adequately covered.

*Corresponding author. Tel: +44 208 725 3079, Fax: +44 208 725 4117, Email: lleung@sgul.ac.uk; lisaleung@doctors.org.uk

Handling Editor: Tom de Potter Peer-reviewer: Kyriakos Dimitriadis

Compliance Editor: Amir Aziz

Supplementary Material Editor: Peregrine Green

© The Author(s) 2019. Published by Oxford University Press on behalf of the European Society of Cardiology.

This is an Open Access article distributed under the terms of the Creative Commons Attribution Non-Commercial License (http://creativecommons.org/ licenses/by-nc/4.0/), which permits non-commercial re-use, distribution, and reproduction in any medium, provided the original work is properly cited. For commercial re-use, please contact journals.permissions@oup.com

Introduction

Pacemaker lead extraction carries a significant risk of venous or cardiac injury resulting in haemothorax or pericardial effusion.^{1–3} Although there is no expert consensus recommendation on periprocedural cardiac monitoring with transoesophageal echocardiography (TOE), it is widely accepted practice to enable the rapid diagnosis of major vascular structural trauma.⁴ Early recognition of this major complication is required for optimal patient outcomes. Transoesophageal echocardiography equipment and suitably trained operators are readily available in the cardiac catheter lab, and its use is considered to be integral to many procedures including pacing lead extraction.

Timeline

Time	Events
Two months prior to urgent transfer to our cardiac centre Current admission	Permanent pacemaker implantation at an- other centre for 2:1 2nd degree atrioven- tricular block
Day 1	Urgent inpatient device extraction and new system re-implant, under general anaes- thesia (GA)
Day 5 Day 10 Day 13	Surgically placed left sided chest drain Video-assisted thoracoscopy procedure • Food contents noted in drain
	 Barium swallow confirmed oesophageal perforation with persistent communica- tion to left pleural cavity Interventional radiology guided nasogas- tric tube placement; patient is nil by mouth
Day 14	Transfer for consideration of urgent surgery under the Upper gastro-intestinal (GI) surgical team. The outcome was that no surgery was performed and the patient was managed totally conservatively
1-year post-event: outpatient clinic review	Patient is independently mobile and stable but physically more limited compared to baseline with reduced exercise capacity

Case presentation

An 87-year-old woman was transferred to our centre for revision of a pacing lead 2 months after implantation of a dual chamber pacemaker. After finding failure of capture on the passive fixation ventricular lead, chest radiography had been performed and showed the lead to be outside the cardiac silhouette, apparently in the left pleural space. The patient had no significant comorbidities and her recorded observations were stable, including height of 156 cm, weight of 64 kg, and a body mass index of 26.3 kg/m².

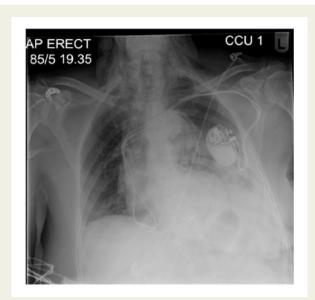

Figure I Chest radiograph demonstrating the pneumomediastinum and left pleural effusion, post-extraction.

We extracted and replaced the lead under general anaesthesia with cardiac surgical cover. Due to the anticipated risk of bleeding into the pericardial or pleural cavities, we performed a peri-procedural TOE and used invasive haemodynamic monitoring. The TOE probe was a standard model (Philips X7-2t) and there were no reports of difficulty or undue resistance with probe insertion. The TOE was performed for a total duration of 15 min. This enabled a review of the cardiac structure and function at the start of the procedure, and the TOE probe was left in situ for the rest of the case. The TOE was used again at the end of the procedure to rule out any pericardial effusion or other structural changes. This patient did not have a history of heart failure and TOE confirmed good left ventricular systolic function. The right ventricle was of normal size and systolic function. A new active fixation right ventricular lead (CapSureFix 5076, Medtronic) was placed in a mid-septal position using left cephalic venous access. This new lead achieved satisfactory sensing and pacing threshold parameters.

The perforating lead, a passive fixation model (CapSure Novus, Medtronic) was removed with the aid of a Liberator[®] Beacon[®] Tip Locking Stylet (Cook Medical). With gentle traction only, the lead was freed and removed entirely. There was no immediate haemodynamic disturbance and at procedure conclusion, there was no evidence of pericardial or significant pleural collections on repeat TOE. The offending lead, including the tip, was inspected and no overt abnormality was evident.

Upon recovery from general anaesthesia, the patient complained of severe chest pain and became hypotensive, requiring intravenous fluids. Emergency chest radiography showed a pneumomediastinum and pleural effusion (*Figure 1*); a transthoracic echocardiogram showed no pericardial effusion and only a small pleural effusion. The initial clinical impression was that this was pulmonary injury from the original offending pacing lead that perforated into the pleural cavity. A computed tomography thorax was performed and reported as confirming the chest radiograph findings only (*Figure 2*).

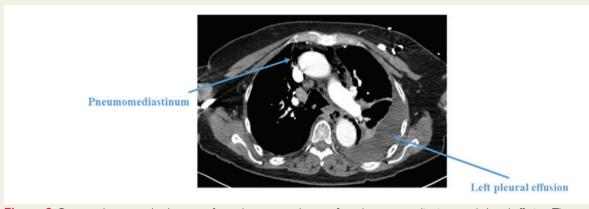

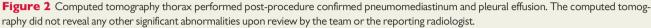

The patient remained systemically unwell with low grade pyrexia, despite broad spectrum antibiotic therapy (intravenous ertapenem was advised by microbiologists as empirical cover; all blood cultures were negative). Her blood pressure was 102/80 mmHg, and she had episodes of tachycardia, in atrial fibrillation at 150 b.p.m. Without supplemental oxygen, her saturations dropped to 90%. Inflammatory markers were markedly raised with a climbing C-reactive protein (CRP) of 433.3 and white cell count of 16. Albumin was low at 16. In our laboratory, the normal reference range for CRP is 0-10 mg/L, for WCC it is $4-11^{9}/L$ and for albumin, the normal range is 35-50 g/L. Kidney function and urine output remained stable and she was cognitively intact. Alongside her deteriorating clinical condition, the pleural effusion also increased in size, raising the possibility of an empyema, so a video-assisted thoracoscopic surgical procedure was performed to drain it. This unexpectedly revealed food material in the chest cavity. A gastrografin study (Figure 3) confirmed the presence of oesophageal perforation, with continued communication to the pleural space. The patient was transferred urgently for a surgical review and possible surgery.

Correspondence from the district general hospital confirmed that the patient was managed conservatively. At 1-year post-event, the patient is well but has not regained her premorbid health status.

Discussion

The literature on the utility of peri-procedural TOE for device extraction cases demonstrates differing opinion and study outcomes. Oestreich *et al.*⁵ reported on a retrospective series of 100 patients having laser lead extraction with continuous TOE monitoring and had three vascular lacerations; the study authors stated that TOE monitoring had allowed a more rapid diagnosis of these complications. However, one patient suffered an upper gastrointestinal bleed due to the TOE probe. Regoli *et al.*⁶ reported on a retrospective series of 168 patients using a predominantly mechanical approach to lead extraction and described one case of superior vena cava laceration. Here, they concluded that continuous TOE monitoring was of limited use.

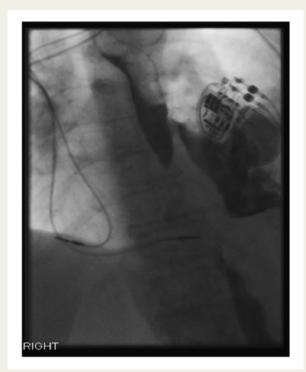

Figure 3 Gastrografin study confirms oesophageal perforation with continued communication into the left pleural cavity.

During consent for a TOE, the procedure would be quoted as low in risk with a major complication rate of <0.5% for oesophageal perforation.^{7,8} The benefit of additional continuous intra-cardiac monitoring makes TOE an attractive adjunct during device extraction procedures, especially in technically challenging cases. A TOE will permit rapid detection of blood in the pericardial or pleural space and enable rapid treatment.⁹ There is no other form of cardiac imaging that can be used in the cardiac catheter lab with higher levels of imaging quality or safety profile.

The potential risks associated with TOE imaging were overlooked in this case, and it is easy to see how this would be similarly applicable across many cardiac centres. This case is a reminder that there are many potential hazards to the patient in the cardiac catheter lab and what may at first seem to be trivial can actually lead to one of the most serious complications and poor patient outcomes.

This case of oesophageal perforation due to TOE related trauma was the worst complication that we have encountered in more than 400 extraction procedures.¹⁰ In retrospect, the advanced age of the patient and the fact that she suffered a perforation of her heart should have warned us that her oesophagus might also be exceptionally delicate. The fact that her TOE was inserted and performed under general anaesthesia may also have contributed to the risk due to lack of patient warning from associated pain sensation. A published systematic review in 2013 of TOE related perforations found that most cases occurred in an intra-operative setting.¹¹ All reported cases were not deemed at high risk of oesophageal perforation. This confirms that there is an absence of reliable markers that would clearly define those at higher risk of TOE-related injury. In the same review, most patients were elderly females. The delayed diagnosis could have led to a fatal outcome in a condition that already carries a poor prognosis.

A TOE should always be included in the patient consenting process, for any procedure where it is required. In cases of unexpected clinical deterioration after a seemingly uneventful procedure, a systematic approach should be applied to identify the offending cause and enable corrective measures to be undertaken. This case report is an important reminder to all operators utilizing TOE for periprocedural purposes that this precautionary measure itself also independently exposes the patient to additional risk.

Supplementary material

Supplementary material is available at *European Heart Journal - Case* Reports online.

Slide sets: A fully edited slide set detailing this case and suitable for local presentation is available online as Supplementary data.

Consent: The author/s confirm that written consent for submission and publication of this case report including image(s) and associated text has been obtained from the patient in line with COPE guidance.

Conflict of interest: none declared.

References

- Deharo JC, Bongiorni MG, Rozkovec A, Bracke F, Defaye P, Fernandez-Lozano I, Golzio PG, Hansky B, Kennergren C, Manolis AS, Mitkowski P, Platou ES. Pathways for training and accreditation for transvenous lead extraction: A European heart rhythm association position paper. *Europace* 2012;**14**:124–134.
- Kantharia BK, Kutalek SP. Extraction of pacemaker and implantable cardioverter defibrillator leads. *Curr Opin Cardiol* 1999;14:44–51.
- Bongiorni MG, Soldati E, Zucchelli G, Di Cori A, Segreti L, De Lucia R, Solarino G, Balbarini A, Marzilli M, Mariani M. Transvenous removal of pacing and implantable cardiac defibrillating leads using single sheath mechanical dilatation and multiple venous approaches: high success rate and safety in more than 2000 leads. *Eur Heart J* 2008;29:2886–2893.
- Caniglia-Miller JM, Bussey WD, Kamtz NM, Tsai SF, Erickson CC, Anderson DR, Moulton MJ. Surgical management of major intrathoracic hemorrhage resulting from high-risk transvenous pacemaker/defibrillator lead extraction. *J Card Surg* 2015;**30**:149–153.
- Oestreich BA, Ahlgren B, Seres T, Zipse MM, Tompkins C, Varosy PD, Aleong RG. Use of transesophageal echocardiography to improve the safety of transvenous lead extraction. *JACC: Clin Electrophysiol* 2015;**1**:442–448.
- Regoli F, Caputo M, Conte G, Faletra FF, Moccetti T, Pasotti E, Cassina T, Casso G, Schlotterbeck H, Engeler A, Auricchio A. Clinical utility of routine use of continuous transesophageal echocardiography monitoring during transvenous lead extraction procedure. *Heart Rhythm* 2015;**12**:313–320.
- Massey SR, Pitsis A, Mehta D, Callaway M. Oesophageal perforation following perioperative transoesophageal echocardiography. Br J Anaesth 2000;84:643–646.
- Mathur SK, Singh P. Transoesophageal echocardiography related complications. Indian J Anaesth 2009;53:567–574.
- Diemberger I, Mazzotti A, Biffi M, Massaro G, Martignani C, Ziacchi M, Reggiani MLB, Battistini P, Boriani G. From lead management to implanted patient management: systematic review and meta-analysis of the last 15 years of experience in lead extraction. *Expert Rev Med Devices* 2013;**10**:551–573.
- Domenichini G, Gonna H, Sharma R, Conti S, Fiorista L, Jones S, Arthur M, Adhya S, Jahangiri M, Rowland E, Gallagher MM. Non-laser percutaneous extraction of pacemaker and defibrillation leads: a decade of progress. *Europace* 2017; 19:1521–1526.
- Sainathan S, Andaz S. A systematic review of transoesophageal echocardiography-induced oesophageal perforation. *Echocardiography* 2013;30: 977–983.