Submit a Manuscript: http://www.wjgnet.com/esps/ Help Desk: http://www.wjgnet.com/esps/helpdesk.aspx DOI: 10.3748/wjg.v22.i7.2165 World J Gastroenterol 2016 February 21; 22(7): 2165-2178 ISSN 1007-9327 (print) ISSN 2219-2840 (online) © 2016 Baishideng Publishing Group Inc. All rights reserved.

TOPIC HIGHLIGHT

2016 Inflammatory Bowel Disease: Global view

Diagnostic imaging and radiation exposure in inflammatory bowel disease

Nekisa Zakeri, Richard CG Pollok

Nekisa Zakeri, Department of Gastroenterology, St George's Hospital, SW17 0QT London, United Kingdom

Richard CG Pollok, Consultant Gastroenterologist and Honorary Senior Lecturer, Department of Gastroenterology, St George's Hospital, SW17 0QT London, United Kingdom

Author contributions: Zakeri N and Pollok RCG both contributed to the literature analysis and writing of this manuscript.

Conflict-of-interest statement: The authors have no conflict of interest to report.

Open-Access: This article is an open-access article which was selected by an in-house editor and fully peer-reviewed by external reviewers. It is distributed in accordance with the Creative Commons Attribution Non Commercial (CC BY-NC 4.0) license, which permits others to distribute, remix, adapt, build upon this work non-commercially, and license their derivative works on different terms, provided the original work is properly cited and the use is non-commercial. See: http://creativecommons.org/licenses/by-nc/4.0/

Correspondence to: Richard CG Pollok, PhD, FRCP, BSc, DTM and H, Consultant Gastroenterologist and Honorary Senior Lecturer, Department of Gastroenterology, St George's Hospital, SW17 0QT London, United Kingdom. richard.pollok@nhs.net

Telephone: +44-208-7251206 Fax: +44-208-7250830

Received: September 21, 2015

Peer-review started: September 23, 2015

First decision: October 14, 2015 Revised: November 2, 2015 Accepted: December 12, 2015

Article in press:

Published online: February 21, 2016

Abstract

Diagnostic imaging plays a key role in the diagnosis

and management of inflammatory bowel disease (IBD). However due to the relapsing nature of IBD, there is growing concern that IBD patients may be exposed to potentially harmful cumulative levels of ionising radiation in their lifetime, increasing malignant potential in a population already at risk. In this review we explore the proportion of IBD patients exposed to high cumulative radiation doses, the risk factors associated with higher radiation exposures, and we compare conventional diagnostic imaging with newer radiation-free imaging techniques used in the evaluation of patients with IBD. While computed tomography (CT) performs well as an imaging modality for IBD, the effective radiation dose is considerably higher than other abdominal imaging modalities. It is increasingly recognised that CT imaging remains responsible for the majority of diagnostic medical radiation to which IBD patients are exposed. Magnetic resonance imaging (MRI) and small intestine contrast enhanced ultrasonography (SICUS) have now emerged as suitable radiation-free alternatives to CT imaging, with comparable diagnostic accuracy. The routine use of MRI and SICUS for the clinical evaluation of patients with known or suspected small bowel Crohn's disease is to be encouraged wherever possible. More provision is needed for out-of-hours radiation-free imaging modalities to reduce the need for CT.

Key words: Diagnostic medical radiation; Inflammatory bowel disease; Small bowel follow-through; Computerised tomography; Nuclear medicine; Magnetic resonance enterography; Small intestine contrastenhanced ultrasonography

© **The Author(s) 2016.** Published by Baishideng Publishing Group Inc. All rights reserved.

Core tip: Due to the chronic and relapsing nature of inflammatory bowel disease (IBD), patients are at risk of exposure to potentially harmful cumulative radiation



doses in their lifetime. Computed tomography (CT) imaging remains responsible for the majority of this radiation exposure. As well as new reduced radiation CT imaging techniques, radiation-free alternatives magnetic resonance imaging and small intestine contrast enhanced ultrasonography have emerged, offering comparable diagnostic accuracy. In this review we explore the proportion of IBD patients exposed to high cumulative radiation doses, the factors associated with higher radiation exposures, and we compare conventional imaging with newer radiation-free imaging techniques for the evaluation of patients with IBD.

Zakeri N, Pollok RCG. Diagnostic imaging and radiation exposure in inflammatory bowel disease. *World J Gastroenterol* 2016; 22(7): 2165-2178 Available from: URL: http://www.wjgnet.com/1007-9327/full/v22/i7/2165.htm DOI: http://dx.doi.org/10.3748/wjg.v22.i7.2165

INTRODUCTION

Inflammatory bowel disease (IBD), consisting of ulcerative colitis (UC) and Crohn's disease (CD), is a chronic relapsing-remitting inflammatory disorder of the gastrointestinal tract. The prevalence of IBD is increasing worldwide, with 2.2 million and 1.4 million people affected in Europe and United States respectively^[1].

Diagnostic imaging is required to aid the diagnosis of IBD, assess disease extent and severity, detect complications including extra-intestinal manifestations, and monitor response to treatment. Due to the relapsing nature of IBD, multiple imaging studies are often required. Despite this, in clinical practice cumulative exposure to radiation is not routinely monitored.

Patients with IBD have an increased lifetime risk of developing colorectal and small intestinal cancers, irrespective of diagnostic radiation exposure^[2,3]. There is growing concern that repeated X-ray based imaging may additionally expose this typically young cohort of patients to harmful cumulative levels of ionising radiation, further increasing their lifetime cancer risk.

In this article we review the proportion of IBD patients exposed to potentially harmful cumulative radiation doses and the risk factors associated with higher radiation exposures. We explore and compare conventional diagnostic imaging and newer radiation-free imaging techniques for the evaluation of patients with IBD.

RADIATION EXPOSURE AND CANCER RISK

Extensive study of the atomic bomb survivors from

Table 1 Radiation doses from gastrointestinal imaging studies in comparison to background radiation, condensed from RadiologyInfo.org^[9] and Mettler *et al*^[10]

Imaging procedure	Average effective dose (m\$v)	Time period for equivalent effective dose from natural background radiation ¹
Multiphase CT abdomen	31	10.3 yr
and pelvis		
PET/CT	25	8.3 yr
CT Abdomen and Pelvis	10	3.3 yr
CT Colonography	10	3.3 yr
CT Abdomen	8	2.7 yr
Barium Enema	8	2.7 yr
Small bowel follow-	5	1.7 yr
through		
X-ray abdomen	0.7	2.8 mo

¹Based on the assumption of an average effective dose of 3 mSv per year from natural background radiation. CT: Computed tomography; PET: Positron emission tomography.

Hiroshima and Nagasaki has formed the basis for quantitative estimates of radiation-induced cancer risk. In this large cohort of survivors, the rates of solid cancer deaths were positively associated with higher radiation doses and younger age of exposure^[4,5]. In a 2012 study of the atomic bomb survivors, the relative risk of solid cancers increased by 29% per decade decrease in the initial age of radiation exposure^[5]. Younger people appear to be inherently more radiosensitive, and have more remaining life-years during which a cancer may develop^[4].

It is estimated that diagnostic medical radiation (DMR) exposure may be responsible for up to 2% of cancers worldwide^[6]. Younger patients and females appear to have the greatest radiation-induced cancer risk^[7]. Epidemiological data suggests that ionising radiation levels as low as 50 millisieverts (mSv) have been implicated in the development of solid tumours^[8]. Potentially harmful radiation exposure is, therefore, commonly defined as cumulative effective dose (CED) > 50 mSv; the equivalent of five computed tomography (CT) abdominal-pelvis scans. A reference table comparing radiation exposure doses of common diagnostic gastrointestinal imaging techniques is included in Table 1^[9,10].

CUMULATIVE RADIATION EXPOSURE IN IBD PATIENTS

Several published studies have attempted to quantify the proportion of IBD patients exposed to potentially harmful cumulative levels of ionising radiation (summarised in Table 2). Desmond *et al*^[11] first evaluated DMR exposure in 354 patients with CD in a single tertiary centre in Ireland. CT imaging accounted for 77.2% of the total DMR exposure. The mean CED was 36.1 mSv and exceeded 75 mSv in 15.5% of patients. More recently, a meta-analysis by Chatu *et*

Table 2 Quantification of the cumulative effective dose of diagnostic radiation received by IBD patients, and factors associated with high cumulative radiation exposure (cumulative effective dose > 50 mSv); adapted from Chatu et al^[12] with permission

Study	Number of patients (n)	Country	Design	Patient population	Outcome CED ≥ 50 mSv	Mean/Median CED (mSv)	Factors associated with high radiation exposure
Newnham <i>et al</i> ^[59] , 2007	100 (62 CD, 37 UC, 1 indeterminate colitis)	Australia	Retrospective study, single tertiary centre, patients recruited consecutively from clinic	Adult (16-84 yr)	11/100 (11%) 9 CD, 2 UC	Median CED 10 mSv	Assessed: age, gender, disease, disease duration, previous surgery, immunomodulator use, referral source Significant: none
Desmond <i>et al</i> ^[11] , 2008	354 CD	Ireland	Retrospective study, single tertiary centre, patients recruited from IBD database July 1992-June 2007	paediatric	CED \geq 75 mSv in 55/354 patients (15.5%)	Mean CED 36.1 mSv	Assessed: age, gender, smoking, FH, disease distribution, disease behaviour, medication, surgical history Significant: age < 17 at diagnosis, upper GI tract disease, penetrating disease, requirement for IV steroids, infliximab use, multiple surgeries
Peloquin <i>et al</i> ^[18] , 2008	215 (103 CD, 112 UC)	United States	Retrospective study, population based inception cohort diagnosed between 1991 to 2001 from Olmsted County	Adult and paediatric (1.2-91.4 yr)	N/A	Median CED CD: 26.6 mSv UC: 10.5 mSv	N/A
Levi <i>et al^[60],</i> 2009	324 (199 CD, 125 UC)	Israel	Retrospective study, single tertiary centre, patients diagnosed Jan 1999-Dec 2006, recruited from IBD database		23/324 (7.1%)	Mean CED CD: 21.1mSv UC: 15.1mSv	Assessed: age, surgery, diagnosis, medical therapy, disease duration, gender Significant: CD, surgery, prednisolone use, disease duration, first year of disease, age
Palmer <i>et al</i> ^{[61} , 2009	1593 (965 CD, 628 UC)	United States	Retrospective study, population based cohort recruited from insurance claims database Jan 2003-December 2004	Paediatric (2-18 yr)	N/A (34% CD, 23% UC exposed to moderate radiation - at least 1 CT or 3 fluoroscopic procedures)	N/A	Assessed: age, gender, region, hospitalisation, surgery, ED encounter, medication Significant: hospitalisation, inpatient GI surgery, ED encounter, use of steroids
Kroeker <i>et al</i> ^[62] , 2011	553 (371 CD, 182 UC)	Canada	Retrospective study, single tertiary centre, patients diagnosed 2003-2008, recruited from IBD database		• '	Mean CED CD: 14.3 mSv UC: 5.9 mSv	Assessed: age at diagnosis, gender, disease distribution, previous surgery Significant: previous surgery
Fuchs <i>et al</i> ^[63] , 2011	257 (171 CD, 86 UC)	United States	Retrospective study	Paediatric (< 18 yr)	15/257 (5.8%) 14 CD, 1UC	Mean CED	Assessed in CD cohort: gender, disease behaviour, previous surgery, disease duration, elevated platelet count at diagnosis Significant: previous surgery, elevated platelet count at diagnosis
Sauer <i>et al^[64],</i> 2011	117 (86 CD, 31 UC)	United States	single tertiary centre, patients reviewed Jan-May 2008 Retrospective study, single tertiary centre, patients diagnosed 2002-2008	Paediatric (2-18 yr)	6/117 (5%) 6 CD	CD: 20.5 mSv UC: 11.7 mSv Median CED CD: 15.6 mSv UC: 7.2 mSv	N/A



2167

Huang <i>et al</i> ^[65] , 2011	105 (61 CD, 32 UC, 12 indeterminate colitis)	United States	Single tertiary paediatric centre, patients identified from medical records	Paediatric cohort (11 mo-18 yr)	6/105 (6%)	Mean CED 15 mSv	Assessed: surgery, disease type, disease location, racioethnic background, anti TNF agents, use of immunomodulators, hospital admissions, age at diagnosis Significant: CD, small bowel involvement, black ethnicity, number of hospital admissions, previous surgery, anti TNF alpha use
Butcher et al ^[17] , 2012	280	United Kingdom	Retrospective study, Single tertiary centre, consecutive patients attending IBD clinic	Adult cohort	6.3% CD	Mean CED 10.17 mSv Median CED 4.12 mSv	Significant: smoking status, disease duration, previous surgery
Jung et al ^[15] , 2013	2199 (777 CD, 1422 UC)	South Korea	Retrospective study, multicentre conducted at 13 university hospitals in South Korea, patients diagnosed July 1987-Jan 2012 included	Adult cohort (Mean age: CD 29.2 yr; UC 42.2 yr)	34.7% CD, 8.4% UC	Mean CED CD: 53.6 mSv UC: 16.4 mSv	Assessed: gender, age at diagnosis, disease duration, disease extent, surgery, hospitalisation, 5-ASA use, steroids, immunomodulator use Significant: For CD - longer disease duration, ileocolonic disease, upper GI tract involvement, surgery, hospitalisation, steroids For UC - surgery, hospitalisation, infliximab use
Chatu <i>et al</i> ^[14] , 2013	415 (217 CD, 198 UC)	United Kingdom	Retrospective study, single tertiary centre, patients consecutively recruited from clinic Jan 2011- June 2011	Adult cohort (Mean age: CD 30.8 yr; UC 36.9 yr)	32/415 (8%) 29 CD, 3 UC	Median CED CD: 7.2 mSv UC: 2.8 mSv	Assessed: gender, age at diagnosis, disease type, steroid use within 3 mo diagnosis, use of immunomodulators or biologics, extraintestinal features, IBD related surgery Significant: males, IBD related surgery
Estay et al ^[13] , 2015	325 (82 CD, 243 UC)	Chile	Retrospective study, patients recruited from IBD Registry 2011-2013	Adult cohort (16-86 yr)	22/325 (6.8%): CD 16 (19.5%); UC 6 (2.5%)	Mean CED 11.97 mSv CD: 29.9 mSv UC: 5.92 mSv	Assessed in CD cohort only: age at diagnosis, disease duration, disease location, disease behaviour, perianal disease, surgery, hospitalisation, medications Significant: longer disease duration, ileal involvement, stricturing disease, treatment with steroids and biological agents, CD related hospitalisation or surgery

UC: Ulcerative colitis; CD: Crohn's disease; IBD: Inflammatory bowel disease; CED: Cumulative effective dose; mSv: Milisieverts of radiation; ED: Emergency department; FH: Family history.

 $al^{[12]}$, evaluated six studies including a total of 1704 IBD patients. It reported a pooled estimate of 8.4% of IBD patients receiving high dose radiation exposure (CED > 50 mSv). More patients with CD (11.1%) were exposed to high cumulative radiation doses (CED > 50 mSv) than patients with UC (2%)^[12].

Similar trends have been found in studies following this meta-analysis. A 2015 retrospective review of

325 IBD patients in Chile, reported 19.5% of patients with CD and 2.4% of patients with UC, to be exposed to CED > $50 \text{ mSv}^{[13]}$. A recent United Kingdom retrospective study of 415 patients with IBD referred from primary care, reported a median total CED of 7.2 mSv in CD patients and 2.8 mSv in UC patients, with 8% of IBD patients overall exposed to CED > 50 mSv. Kaplan Meier analysis projected a probability



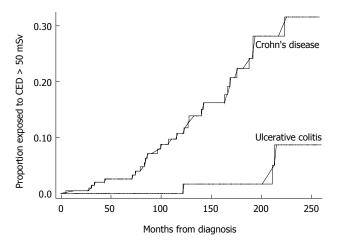

Figure 1 Kaplan Meier analysis showing the cumulative probability of being exposed to cumulative effective dose > 50 mSv from diagnosis according to inflammatory bowel disease type (Chatu *et al*¹⁴), 2013).

of exposure to CED > 50 mSv of 6% and 14% at 10 years and 15 years from IBD diagnosis respectively (Figure 1) $^{[14]}$.

Concerningly, a retrospective study of IBD patients in South Korea, conducted across 13 university hospitals, reported even higher proportions of patients exposed to potentially harmful radiation levels. 34.7% of patients with CD and 8.4% of patients with UC were exposed to CED > 50 mSv^[15]. CT imaging accounted for the vast majority of this radiation exposure (81.6% of the total CED in CD vs 71.2% in UC)^[15], indicating that overuse of CT imaging remains a concern worldwide, and may reflect limited availability or lack of awareness of preferable imaging modalities.

Despite the high proportion of IBD patients exposed to high radiation doses, cumulative radiation exposures are not routinely recorded in clinical practice. The creation of IBD radiation diaries has been proposed to log total radiation exposures^[16], and improve recognition among physicians where a patient has previously been exposed to ionising radiation.

FACTORS ASSOCIATED WITH INCREASED RADIATION EXPOSURE IN IBD PATIENTS

Risk factors for high radiation exposure in IBD patients have been widely studied^[11-15,17]. In a cohort of 354 adult and paediatric patients with CD, Desmond *et al*^[11] identified that patients diagnosed under the age of 17, patients with upper gastrointestinal (GI) disease, penetrating disease, multiple surgeries, or those that required intravenous steroids or infliximab, were at greater risk of receiving high cumulative radiation exposure. Following this, a 2012 meta-analysis of five studies evaluating risk factors in 2627 IBD patients, found a significant association with only previous IBD related surgery and corticosteroid use. The pooled adjusted odds ratios were 5.4 and 2.4, respectively^[12].

Across studies, patients with CD consistently appear to receive higher cumulative radiation exposures than patients with UC, possibly due to a greater likelihood of extraluminal complications commonly examined by CT. After adjusting for time since symptom onset, a retrospective study by Peloquin *et al*^[18] (2008) found patients with CD to be exposed to 2.46 times more diagnostic radiation than patients with UC (median CED 26.6 mSv in CD *vs* 10.5 mSv in UC).

A summary of outcomes from studies investigating predictive factors for high radiation exposure in IBD patients is provided in Table 2. While there are discrepancies regarding the significance of some associations, the majority of the risk factors described are surrogate markers of disease activity and severity. It is therefore apparent that patients with more severe disease, who are more likely to receive corticosteroids and require surgery, undergo more diagnostic imaging including greater use of CT imaging, to guide further management.

DIAGNOSTIC IMAGING MODALITIES IN IBD

Small bowel follow-through

A 2011 survey revealed small bowel follow-through (SBFT) to be the most frequently performed investigation in the United Kingdom for the assessment of small bowel CD^[19]. CT was predominantly performed for suspected extra-luminal complications or obstruction[19]. SBFT and small bowel enteroclysis (SBE) have, for many years, been the routine firstline imaging modalities to evaluate small bowel involvement in patients with suspected or confirmed CD. Both SBFT and SBE have similar sensitivities (85%-95%) and specificities (89%-94%) for detecting radiological features of CD^[20]. SBFT is usually preferred for patient tolerance, since nasal or oral intubation is not required. However, these techniques both employ ionising radiation and appear to have lower diagnostic accuracy compared to newer cross-sectional imaging modalities[21,22].

In a 2005 United States study, SBFT had a lower diagnostic yield for mild to moderate CD compared to CT enterography, video capsule endoscopy and ileoscopy. A 2009 Korean study of 30 patients with CD, found a significantly lower sensitivity of SBFT for the detection of extra-enteric complications (P < 0.01), although no significant difference in the detection of active terminal ileitis, compared to CT and magnetic resonance enterography (MRE)^[22]. Barium based studies may still have a role to play in the evaluation of small bowel CD, but are increasingly being replaced by alternative imaging modalities such as CT, MRE and small bowel ultrasound.

CT

In the United States, CT has largely superseded



SBFT as the preferred first-line imaging modality for CD. Between 2002 and 2007, there was a reported 840% increase in the use of CT enterography in IBD patients in Minnesota, United States^[6]. Similarly, a 310% increase in use of abdominal CT imaging was reported in a United Kingdom study of IBD patients between 1990 and $2010^{[14]}$. CT imaging offers the advantages of widespread availability, rapid acquisition of images, high sensitivity and specificity for the detection of intramural and extra-intestinal disease, as well as being well tolerated by patients^[4]. The effective radiation dose is, however, considerably higher than other abdominal imaging modalities (Table 1)^[9,10]. The United States National Research Council estimates that one out of every 1000 patients undergoing a 10 mSv CT scan will develop a radiation-induced cancer in their lifetime [23].

Conventional CT abdominal-pelvis imaging is typically used for the detection of extra-intestinal complications of IBD, such as abscesses, fistula, bowel obstruction or perforation. It may have a limited role in the assessment of colonic disease activity. A small study by Patel *et al*^[24] of 23 patients with UC (2012), identified positive correlation of contrast-enhanced CT features (bowel wall thickening, mucosal hyperenhancement and mural stratification), compared with clinical assessment (P < 0.05) and colonoscopy (P < 0.0001) in evaluating UC disease severity. However, only increasing bowel wall thickness on CT correlated with histological disease severity.

Conventional CT is limited in its assessment of small bowel inflammation due to artefact produced from collapsed bowel loops. CT enterography (CTE) is a newer imaging technique, combining high resolution CT scanning with mutiplanar reconstructions after administration of an oral and parenteral contrast which acts to promote bowel loop distension. This improves visualisation of the small bowel mucosa, enabling more accurate assessment of small bowel disease activity^[25]. High correlation has been shown between quantitative measures of bowel wall thickness and terminal ileal mural attenuation at CTE compared with ileocolonoscopy and histological analysis in active CD^[26]. Furthermore, CTE may be a useful adjunct to ileocolonoscopy. In a 2012 study of 153 patients with CD in the United States, CTE detected active small bowel disease in 36 of the 67 patients (54%) with normal ileoscopy appearances. The negative ileoscopy results were largely due to disease "skipping" of the terminal ileum, or confinement to intramural or mesenteric distal ileum. CTE also detected extracolonic CD in 26% of patients[27].

Data for the benefit of CTE in assessing colonic disease is limited. A small study analysing CTE in 35 patients with inflammatory colitis, identified a sensitivity of 93% and specificity of 91% for the detection of moderate to severe disease in well-distended colons. However, there was a tendency for CTE to underestimate the full extent and severity of colonic

disease[28].

CT colonography (CTC) is an emerging imaging technique developed for colonic evaluation. While colonoscopy remains standard practice for the assessment of colonic disease, CTC may offer advantages where colonoscopy is incomplete or contraindicated. The majority of data comparing CTC and colonoscopy has been obtained from studies detecting colorectal cancer^[25]. Only a few studies have investigated the efficacy of CTC in IBD, hence its role is not clearly defined. A small German prospective study of 21 IBD patients suggested sensitivities of 63.6% and 100% for the identification of acute and chronic IBD by CTC, with a specificity of 75% and 100% respectively^[29]. CTC requires full bowel preparation, as well as air or carbon dioxide insufflation for colonic distension, and therefore is not always well tolerated. There have been reported cases of CTC-induced bowel perforation as well. Although the perforation rate is low, at around 0.04%, CTC is generally avoided in the acute phase of IBD[30].

Unfortunately while CT performs very well as an imaging modality there is an emerging recognition that it is responsible for the majority of the total radiation dose to which IBD patients are exposed^[11-13,15]. Indeed in a recent study from Chile, abdominal-pelvic CT and CT enteroclysis accounted for 93.6% of the total CED exposure^[13]. Excessive use of CT imaging in IBD patients presenting to the emergency department (ED) has also raised concern. In a study from the United States, no significant findings were observed in 32.8% of CT imaging studies carried out in IBD patients in the ED^[31]. Preliminary algorithms to avoid inappropriate use of CT imaging in IBD patients presenting to the ED have been proposed and require validation^[31,32].

Reduced radiation dose CT

Due to concerns regarding high radiation exposure from CT imaging, recent developments in technology have paved the way for strategies to reduce the radiation dose associated with CT imaging, without compromising diagnostic imaging quality. These techniques include tube current (mA) modulation, lowering tube potential modulation (kV), and minimising the number of dynamic CT phases^[33]. Multiphase CT abdomen and pelvis imaging exposes a patient to around 31 mSv, equivalent to over three times the radiation dose of standard CT abdominalpelvis imaging^[9]. Single-phase CTE is in most cases believed to be sufficient to evaluate small bowel CD^[33]. Reduced radiation CT techniques may help to lessen cumulative radiation exposures and bridge the gap in situations where radiation-free imaging is not widely available.

Nuclear medicine imaging

Technetium-99-m hexamethyl-propyleneamine oxime (99mTc-HMPAO) labeled white blood cell scintigraphy is an imaging technique that employs radioactive isotopes



to detect active inflammation^[34]. It may be used in IBD to assess disease activity, but due to limited availability and high cost, it is not routinely performed. 99mTc-HMPAO white cell scintigraphy can visualise the entire GI tract and emits a lower radiation dose than CT (2-4 mSv)[35]. Reported uses include evaluating responses to treatment and differentiating between disease relapse and fibrotic tissue post surgery^[36]. It also has a role in assessing disease extent in acute severe colitis, where colonoscopy is usually contra-indicated. A United Kingdom study by Subramanian et al[37] of 135 patients with UC, noted substantial correlation (k = 0.7) between 99mTc-HMPAO white cell scintigraphy and histological assessment of the proximal extent of disease involvement in patients with UC. Scintigraphy performed better than colonoscopy (P = 0.02) in assessing patients with more extensive colitis, while colonoscopy predicted disease extent more accurately in patients with limited colitis (P = 0.002)^[37].

Positron emission tomography (PET) is a non-invasive nuclear imaging technique that provides three dimensional, quantitative imaging. It is primarily used for tumour staging, though preliminary data has shown it may have some value in the diagnosis of IBD^[38,39]. PET imaging is expensive and its availability is limited to certain centres. Data on the potential role of Fluorine-18-Fluorodeoxyglucose/PET (¹⁸F-FDG/PET) and PET/CT in IBD is limited and requires further review. Routine use of PET/CT for IBD assessment is unlikely due to the high doses of radiation involved (table 1)^[9,10].

RADIATION-FREE DIAGNOSTIC IMAGING MODALITIES

In view of the concerns over cumulative radiation exposure in IBD patients, alternative radiation-free imaging strategies have emerged as a focus of interest, and are increasingly being favoured in clinical practice. Studies comparing the diagnostic accuracies for radiation-free imaging *vs* conventional imaging modalities in small bowel CD are summarised in Table 3

A 2008 meta-analysis by Horsthuis $et\ al^{[40]}$ comparing magnetic resonance imaging (MRI), ultrasonography (US), scintigraphy and CT across 33 studies, showed high per-patient sensitivity for the diagnosis of IBD with no significant differences between imaging modalities. Mean sensitivity estimates were 93%, 90%, 88% and 84% for MRI, US, white cell scintigraphy and CT respectively. Perpatient specificity was also high and comparable across imaging modalities: 93%, 96%, 85% and 95% for MRI, US, scintigraphy and CT respectively. The only significant difference was a lower specificity for scintigraphy compared to US (P=0.009)^[40]. Mean perbowel-segment sensitivity estimates were lower across all imaging modalities (70%, 74%, 77% and 68% for

MRI, US, scintigraphy and CT respectively). Per-bowel-segment analysis showed CT to be significantly less sensitive and specific compared to MRI (P=0.037) and scintigraphy (P=0.006)^[40]. More recently, a 2011 systematic review by Panés $et\ al^{[41]}$ also compared US, MRI and CT for the assessment of disease location and extension in CD. Overall, US had superior diagnostic accuracy for the detection of disease localised to the terminal ileum and colon, while MRI performed better than US for the detection of CD lesions in the jejunum and proximal ileum. CT and MRI demonstrated similar diagnostic accuracy for the assessment of CD extension and activity^[41].

MRE

MRE is a non-invasive technique used to obtain cross-sectional imaging of the small bowel without exposure to diagnostic medical radiation. MRE provides superior soft tissue contrast resolution compared to CTE, allowing detailed visualisation of inflammatory and fibrotic bowel wall^[42]. A 2011 Italian prospective study by Fiorino et al[43] compared MRE and CTE in 44 patients with ileocolonic CD. They found comparable accuracy between MRE and CTE in localising CD, assessing bowel wall thickening, bowel wall enhancement and enteroenteric fistula. However, MRE was superior to CTE in detecting strictures (P =0.04) and ileal wall enhancement (P = 0.02). A 2014 meta-analysis by Qiu et al^[44] of 290 CD patients across six studies, found no significant difference between the diagnostic accuracy of MRE and CTE in detecting active small bowel CD and its complications including fistula, stenosis and abscess formation.

Given its proven diagnostic accuracy, updated guidelines by the European Crohn's and Colitis Organisation and the European Society of Gastro-intestinal and Abdominal Radiology, advocate increased routine usage of MRI for the assessment of small bowel CD, to reduce radiation exposure in this cohort of patients^[45].

Recently, diagnostic indices from MRE have been developed to attempt to quantify disease severity. The magnetic resonance index of activity score has demonstrated a significant correlation with the CD endoscopic index of severity^[42]. In perianal CD, MRI remains the preferred imaging modality, permitting accurate diagnosis and staging of perianal fistula^[42]. Drawbacks of MR imaging, however, include higher procedure costs, lengthy acquisition times and limited availability, particularly out of routine working hours.

The efficacy of MR Colonography (MRC) for the evaluation of colonic disease activity in IBD is less well defined. A 2005 study comparing MRC using contrast gadolinium enemas, to standard colonoscopy in 22 patients with suspected or known IBD revealed disappointing results, with a per-segment sensitivity of 58.8% and 31.6% for identifying colonic inflammation in UC and CD respectively^[46]. Other studies have

Table 3 Comparison of diagnostic accuracies of radiation-free imaging (ultrasonography/magnetic resonance imaging) vs conventional ionising radiation imaging for the evaluation of small bowel Crohn's disease

Study	Country	Number of patients (n)	Design	Imaging compared	Study findings
Low et al ^[66] , 2000	United States	26 CD	Prospective study,	Contrast enhanced MR with single phase CT using findings from surgery, barium studies, endoscopic and histological findings as reference standard	wall, mural thickening or enhancement and
Maconi <i>et al^[67],</i> 2003	Italy	128 CD	Single centre Prospective study, consecutive CD patients who underwent surgery immediately after diagnostic work-up	US, barium studies, CT to detect internal fistulae and intra-abdominal abscesses compared to intraoperative findings	Detecting internal fistula: comparable diagnostic accuracy of US (85.2%) and barium X-ray (84.8%) studies Sensitivity US (71.4%), X-ray (69.6%), Specificity US (95.8%), X-ray (95.8%) Detection of abscesses: US (90.9%), CT (86.4%) Overall diagnostic accuracy higher with CT than US (91.8% vs 86.9%) due to false positives with US
Parente <i>et al</i> ^[49] , 2004	Italy	102 CD	Prospective study, consecutive patients with proven CD by BE and ileocolonoscopy enrolled from IBD clinic Dec 2002-July 2003 Adult cohort (≥ 18 yr)	Conventional US vs oral contrast enhanced US, compared to BE and ileocolonoscopy as gold standard	Per segment analysis: Superior diagnostic accuracy of contrast US in detecting small bowel CD. Sensitivity: conventional US 91.4%, contrast US 96.1% Good correlation of disease extent measurements with BE: US (r = 0.83), contrast US (r = 0.94) Higher sensitivity and specificity with contrast US in detecting ≥ 1 small bowel strictures: Sensitivity: US (74%), contrast US (88.8%) Specificity: US (93.3%), contrast US (97.3%) US and contrast US more accurate in detecting internal fistulas than BE, but no significant difference in diagnostic accuracy between US and contrast US. US (80%), contrast US (86%), BE (67%) Significantly improved interobserver variability between sonographers with contrast US for detecting bowel wall thickness and disease location
Calabrese <i>et al</i> ^[55] , 2005	Italy	28 CD	Prospective study, consecutive patients recruited from IBD clinic Adult cohort (age range 21-60 yr)	SICUS (performed by a sonologist of 1 yr experience) vs TUS (performed by an experienced sonologist of 10 yr experience), compared to SBE as gold standard	Sensitivity for detection of small bowel lesions: 96% TUS, 100% SICUS Greater correlation of extension of lesions between SICUS and SBE ($r = 0.88$) vs TUS and SBE ($r = 0.64$) Sensitivity for detection of ≥ 1 stricture: 76% TUS, 94% SICUS Sensitivity and specificity for assessing prestenotic dilatation: 50% and 100% for TUS, vs 100% and 90% for SICUS
Horsthuis et al ^[40] , 2007	Amsterdam	1735 (sample size 15-440)	Meta-analysis of 33 prospective studies published between Jan 1993- Feb 2006 Adult and paediatric cohort (age range 2-86 yr)	US, MRI, scintigraphy, CT US evaluated in 11 studies, MRI in 11, scintigraphy in 9 and CT in 7 studies	Per-patient analysis: Significantly lower specificity for scintigraphy vs US. No significant difference between mean sensitivities for diagnosis of IBD Sensitivities: 89.7% US, 93% MRI, 87.8% scintigraphy, 84.3% CT Specificities: 95.6% US, 92.8% MR, 84.5% scintigraphy, 95.1% CT Per bowel segment analysis: Significantly lower sensitivity and specificity for CT compared to scintigraphy and MRI. Sensitivities: 73.5% US, 70.4% MRI, 77.3% scintigraphy, 67.4% CT. Specificities: 92.9% US, 94% MRI, 90.3% scintigraphy, 90.2% CT

Suddiki et al March Support Seventh Kornes Sundiki et al March Support Sundiki et al March Sundiki et al						
Scheight of alim 2009 United States Sa CD Prospective blinded study, single centure vices result browed CD Agril 2008 Adult ocheer (age range 20-63 yr) Contrast MRE and CTE indestified active small browed CD Sangle centure vices and support of capture study Single centure vices and support of alim 2009 The politic of alim 2009 The polit	Lee et al ¹²² , 2009	South Korea	30 CD	single centre, consecutive patients with known or suspected CD enrolled Adult cohort (age range	for detection of active small bowel inflammation and extraenteric complications with ileocolonoscopy as	and SBFT for the detection of active terminal ileitis. Sensitivity CTE (89%), MRE (83%), SBFT (67%-72%) Significantly higher sensitivity for MRE (100%) and CTE (100%) compared to SBFT (32% reader 1, 37% reader 2) for the detection of extraenteric
Trospective study, Single centre, symptomatic patients with proven C1 and a suspected relapse, recruited from outpatient clair. Adult and paediatric cohort (age range 14-70 yr) Mean age 43.8 yr	Siddiki <i>et al^[68],</i> 2009	United States	33 CD	study, single centre, consecutive patients with suspected active small bowel CD April 2005-May 2008 Adult cohort	MRE, CTE compared	No significant difference between sensitivity of MRE (90.5%) and CTE (95.2%) in detecting active small bowel CD In 8 cases (24%) MRE and CTE identified active small bowel inflammation not detected at ileocolonoscopy MRE significantly lower image quality score
Schreyer et al ^[78] , 2010 Germany Fingle centre, Single centre, Patients with advanced CD and acute abdominal pain attending the emergency department Adult cohort Spain N/A Systematic review of 68 prospective studies, minimum 15 patients per study Sease extent and activity, detection of complications Forino et al ^[48] , 2011 Italy 1 taly 1 taly 1 taly 4 t CD 1 Prospective study, Single centre, consecutive patients with ileocolonic CD requiring endoscopic or radiological evaluation Enrolled 2006-2009 Adult cohort (> 18 yr) Mean age 44 yr Single centre, consecutive patients with ileocolonic CD requiring endoscopic or radiological evaluation Enrolled 2006-2009 Adult cohort (> 18 yr) Mean age 44 yr Single centre, consecutive patients with ileocolonic CD requiring endoscopic or radiological evaluation Enrolled 2006-2009 Adult cohort (> 18 yr) Mean age 44 yr Single centre, consecutive patients with ileocolonic CD requiring endoscopic or radiological evaluation Enrolled 2006-2009 Adult cohort (> 18 yr) Mean age 44 yr Single centre, consecutive patients with ileocolonic CD requiring endoscopic or radiological evaluation Enrolled 2006-2009 Adult cohort (> 18 yr) Mean age 44 yr Mean age 44 yr Single centre, consecutive patients with ileocolonic CD requiring endoscopic or radiological evaluation Enrolled 2006-2009 Adult cohort (> 18 yr) Mean age 44 yr Mean age 44 yr Mean age 44 yr ME significantly superior in localising CD, brower for disease, activity and specificity of MRE and CTE in localising CD, brower and MRE CTE and MRE to disease activity and extension. US accuracy lower for disease activity activity of endescopes activity activity detection of diagnosis of CD, assessment of diagnosis of CD, diagnosis of CD, di	Ippolito et al ^[69] , 2009	Italy	29 CD	Prospective study, Single centre, symptomatic patients with proven CD and suspected relapse, recruited from outpatient clinic Adult and paediatric cohort (age range 14-70 yr)	contrast multi- detector CTE	Complete agreement between MRE and CTE in classification of disease activity (k = 1) Good level of agreement between MRE and CTE for wall thickening and mucosal hyperenhancement (k = 1), comb (k = 0.9) and halo signs (k = 0.86) CTE superior to MRE in detecting fibrofatty proliferation (P = 0.045) MRE depicted higher number of fistulas than
Panés et al ⁽⁴¹⁾ , 2011 Spain N/A Systematic review of 68 prospective studies, minimum 15 patients per study Study Study Sensitivity for diagnosis of suspected CD and evaluation of disease activity: US 84%, MRI 90% careave that activity, detection of complications Fiorino et al ⁽⁴³⁾ , 2011 Italy 44 CD Prospective study, Single centre, consecutive patients with ileocolonic CD requiring endoscopic or radiological evaluation Enrolled 2006-2009 Adult cohort (> 18 yr) Mean age 44 yr Spain N/A Systematic review of 68 prospective studies, minimum 15 patients per study Study Sesses disease activity for diagnosis of suspected CD and evaluation of disease activity: US 92%, MRI 90% CT similar accuracy to MRI for assessment of disease activity and extension. US accuracy lower for disease activity and extension. US accuracy of fistulas, abscesses, stenosis. US higher false positive for abscesses MRE significantly superior to CTE in detecting internal strictures: sensitivity (92% vs 85%), accuracy (95% vs 91%), specificity (90% vs 51%) and accuracy (95% vs 91%), specificity of diagnosis of suspected CD and evaluation of disease activity: US 92%, MRI 90% CT similar accuracy to MRI for assessment of disease activity and extension. US accuracy lower for disease activity and extension. US accuracy lower for disease activity and extension. US accuracy 10% vs 85%) and accuracy (95% vs 91%), specificity of diagnosis of Suspected CD and evaluation of disease activity: US 92%, MRI 90% CT similar accuracy to MRI for assessment of disease activity and extension. US accuracy lower for disease activity and extension. US accuracy 10% vs 85%) Accuracy (95% vs 91%), specificity of MRE and CTE in loca	Schreyer et al ^[70] , 2010	Germany	53 CD	Retrospective study, Single centre, Patients with advanced CD and acute abdominal pain attending the emergency department		between CT and MRE No significant difference in diagnosis of small bowel inflammation between CT (69.4%) and MRE (71.4%) CT detection of lymph nodes significantly higher than MRE No significant difference in detection of fistulae (CT $n = 25$, MRE $n = 27$) or abscesses (CT $n = 32$,
Fiorino et al ^[43] , 2011 Italy 44 CD Prospective study, Single centre, consecutive patients with ileocolonic CD requiring endoscopic or radiological evaluation Enrolled 2006-2009 Adult cohort (> 18 yr) Mean age 44 yr MRE significantly superior to CTE in detecting internal strictures: sensitivity (92% vs 85%), accuracy (95% vs 91%), specificity (90% vs 51%) Overall no significant difference in sensitivity and specificity of MRE and CTE in localising CD, bowel wall thickening, bowel wall enhancement, enteroenteric fistulas, detection of abdominal nodes, perivisceral fat enhancement Per segment analysis, MRE significantly superior to CTE in detecting internal strictures: sensitivity (92% vs 85%), accuracy (95% vs 91%), specificity (90% vs 51%) Overall no significantly superior to CTE in detecting and complications in ileocolonic CD, using ileocolonoscopy as reference standard Per segment analysis, MRE significantly superior to CTE in detecting internal strictures: sensitivity (92% vs 81%), bowel wall thickening, bowel wall enhancement, enteroenteric fistulas, detection of abdominal nodes, perivisceral fat enhancement Per segment analysis, MRE significantly superior to CTE in detecting ileal wall enhancement, with higher sensitivity (93% vs 81%), MRE significantly superior in localising rectal disease, with higher accuracy (93% vs 85%), specificity (100% vs 50,9%) but lower sensitivity	Panés <i>et al</i> ^[41] , 2011	Spain	N/A	68 prospective studies, minimum 15 patients per	diagnosis of CD, assessment of disease extent and activity, detection of	Sensitivity for diagnosis of suspected CD and evaluation of disease activity: US 84%, MRI 93% Specificity for diagnosis of suspected CD and evaluation of disease activity: US 92%, MRI 90% CT similar accuracy to MRI for assessment of disease activity and extension. US accuracy lower for disease proximal to terminal ileum US, CT, MRI all high accuracy for detection of fistulas, abscesses, stenosis. US higher false
·	Fiorino <i>et al</i> ^[43] , 2011	Italy	44 CD	Single centre, consecutive patients with ileocolonic CD requiring endoscopic or radiological evaluation Enrolled 2006-2009 Adult cohort (> 18 yr)	assess disease activity and complications in ileocolonic CD, using ileocolonoscopy as	MRE significantly superior to CTE in detecting internal strictures: sensitivity (92% vs 85%), accuracy (95% vs 91%), specificity (90% vs 51%) Overall no significant difference in sensitivity and specificity of MRE and CTE in localising CD, bowel wall thickening, bowel wall enhancement, enteroenteric fistulas, detection of abdominal nodes, perivisceral fat enhancement Per segment analysis, MRE significantly superior to CTE in detecting ileal wall enhancement, with higher sensitivity (93% vs 81%) and accuracy (88% vs 81%), but lower specificity (72% vs 81%). MRE significantly superior in localising rectal disease, with higher accuracy (93% vs 85%), specificity (100% vs 50,9%) but lower sensitivity



Jensen <i>et al</i> ^[71] , 2011	Denmark	50 CD	Prospective, multicentre study, patients with symptomatic pre- existing CD requiring small bowel imaging for treatment decisions	MRE and CTE compared with gold standard of ileoscopy or surgery	No significant difference between MRE and CTE for detection of small bowel CD MRE: sensitivity 74%, specificity 80% CTE: sensitivity 83%, specificity 70% No significant difference for detection of small bowel stenosis. MRE: sensitivity 55%, specificity 92%. CTE: sensitivity 70%, specificity 92%
Chatu <i>et a</i> l ^[50] , 2012	United Kingdom	143 CD	Retrospective study, single tertiary centre, all symptomatic patients with known or suspected CD who underwent SICUS retrospectively were reviewed June 2007-Dec 2010 Adult cohort Mean age 36 yr	1,7	Sensitivity of SICUS in detecting active small bowel CD in known or suspected cases 93%, specificity 99%, positive predictive value 98%, negative predictive value 95% Agreement between SICUS with SBFT (k = 0.88), CT (k = 0.91), histological findings (k = 0.62), CRP (k = 0.07)
Pallotta <i>et al^[51],</i> 2012	Italy	49 CD	Prospective study, consecutive patients, adult and paediatric CD who underwent resective bowel surgery Jan 2000-Oct 2010 Mean age 37.7 yr (Age range 12-78 yr)	to intraoperative and histological	SICUS ability to: Detect at least one stricture: Sensitivity 97.5%, specificity 100%, $k=0.93$ Detect two or more strictures: Sensitivity 75%, specificity 100%, $k=0.78$ Detect fistulas: Sensitivity 96%, specificity 90.5%, $k=0.88$ Detect intra-abdominal abscesses: Sensitivity 100%, specificity 95%, $k=0.89$
Qiu et al ^[44] , 2014	China	290 CD	Systematic review with meta-analysis including six studies, all prospective with enrollment of consecutive CD patients	MRE and CTE in detecting active small bowel CD and complications	Pooled sensitivity MRE in detecting active small bowel CD: 87.9%, specificity 81.2% Pooled sensitivity CTE in detecting active small bowel CD 85.8%, specificity 83.6% No significant difference between MRE and CTE in detecting fistula, stenosis and abscesses.
Kumar <i>et al</i> ^[52] , 2015	United Kingdom	67 CD	Retrospective study, Single tertiary centre. Adult cohort (age 18.8-68.9 yr) CD patients requiring resective bowel surgery within 6 mo of SICUS/ MRE investigation being performed June 2007-December 2012	SICUS and MRE compared to intraoperative findings	Sensitivity of SICUS and MRE in detecting: Strictures: 87.5%, 100% Fistulae: 87.7%, 66.7 Abscesses: 100%, 100% Bowel dilatation: 100%, 66.7% Bowel wall thickening: 94.7% and 81.8% Compared with surgery, high level of agreement of SICUS, MRE in: Localising strictures: k = 0.75, 0.88 Fistulae: k = 0.82, 0.79 Abscesses k = 0.87, 0.77 High level of agreement between SICUS and MRE in identifying stricturing disease (k = 0.84), number and location of strictures (k = 0.85),
Aloi et al ^[53] , 2015	Italy	25 CD	Single tertiary centre for paediatric IBD Paediatric cohort with known or suspected small bowel CD	MRE, SICUS, CE for diagnosis of small bowel CD	fistulae (k = 0.65), mucosal thickening (k = 0.61) Jejunum: Specificity CE significantly lower (61%) than MRE. No significant difference in sensitivity: SICUS 92%, CE 92%, MRE (75%) Proximal and mid-ileum: Specificity CE significantly lower. No significant difference in sensitivity: MRE 100%, CE 100%, SICUS 80% Terminal ileum: Sensitivity of SICUS and MRE (94%, 94%) higher than CE (81%), CE more specific

CD: Crohn's disease; MRE: Magnetic resonance enterography; CT: Computed tomography; CTE: Computerised tomography enterography; SICUS: Small intestine contrast-enhanced ultrasonography; CE: Capsule endoscopy; BE: Barium enteroclysis; SBFT: Small bowel follow-through; US: Ultrasonography; MRI: Magnetic resonance imaging.

since produced more promising results. A German study of 23 patients with suspected IBD, comparing MRC using water enemas to colonoscopy findings, identified a sensitivity of 87% and specificity of 100% for detecting colonic inflammatory changes^[47]. Recent studies have supported the reliability of diffusion

weighted imaging MRC (DWI-MRC) for detecting colonic inflammation in UC, without the need for bowel preparation^[48]. Advances in contrast media and DWI-MRI may increase the sensitivity and role of MRC in evaluating colonic inflammation in IBD, particularly in patients intolerant to colonoscopy. However, larger



scale comparative data is still required.

Trans-abdominal US and small intestine contrastenhanced US

Trans-abdominal US has increasingly been favoured as a non-invasive imaging tool useful for the diagnosis of small bowel CD. It has advantages over SBFT in detecting extra-intestinal disease, is more cost effective and better tolerated than MRI, and avoids the radiation exposure of CT imaging. However, conventional trans-abdominal US is often limited by the presence of endoluminal gas and collapsed bowel walls, which may obscure pathology^[49]. Administering oral contrast prior to performing US promotes bowel loop distension, improving bowel wall visualisation. As a consequence, small intestine contrast-enhanced US (SICUS) has emerged as a more accurate alternative to conventional US for the diagnosis and monitoring of small bowel CD^[45,49].

A prospective Italian study by Parente et al^[49] of 102 patients with CD, compared conventional US with SICUS for the diagnosis of CD and its intraluminal complications. Per-segment analysis revealed a superior diagnostic accuracy of SICUS in detecting small bowel CD. Indeed use of an oral anechoic contrast agent resulted in an increase in sensitivity from 91.4% to 96.1% $^{[49]}$. SICUS was also more accurate than conventional US in detecting strictures and measuring the extent of small bowel involvement. Both conventional US and SICUS had a higher diagnostic accuracy than SBE in detecting fistulas, using intra-operative findings as the gold standard^[49]. More recently, a United Kingdom-based study of 143 patients with suspected or known CD, found SICUS to have a similar diagnostic yield compared to SBFT and CT (k coefficient 0.88 and 0.91 respectively) for the detection of features of small bowel CD in routine clinical practice^[50]. The sensitivity and specificity of SICUS for the detection of active small bowel CD was 93% and 99% respectively, with a positive predictive value of 98% and a negative predictive value of 95%. Furthermore, there was substantial agreement between SICUS and histology obtained at ileocolonoscopy or surgery $(k = 0.62)^{[50]}$.

SICUS may also have a role to play in the preoperative assessment of CD. A prospective study by Pallotta $et\ al^{[51]}$ of 49 patients with CD, compared SICUS with intra-operative findings for the detection of small intestinal complications of CD. SICUS demonstrated high sensitivity and specificity for the detection of small bowel strictures (97.5% sensitivity, 100% specificity, k=0.78), fistulas (96% sensitivity, 90.5% specificity, k=0.88), and abscesses (100% sensitivity, 95% specificity, k=0.89). Similarly, Kumar $et\ al^{[52]}$ compared SICUS and MRE in routine clinical practice with intra-operative findings in patients with CD requiring surgery. Correlating SICUS and MRE with surgery, there was a high level of agreement in

localising strictures (k = 0.75, k = 0.88), fistulae (k = 0.82, 0.79) and abscesses (k = 0.87, 0.77)^[52].

SICUS may be particularly well suited to investigating small bowel CD in children, where routine additional challenges include poorer tolerance to ileocolonoscopy (IC) requiring general anaesthetic, difficulty lying still for a time-consuming MRI, and increased sensitivity to ionising radiation. A recent prospective study by Aloi et al^[53] compared MRE, SICUS and video capsule endoscopy in the evaluation of 25 children with suspected or known CD. Overall there was no significant difference among the three imaging modalities for the detection of active small bowel CD. Combining diagnostic imaging improved collective sensitivities, and combining SICUS with the serological marker C-reactive protein increased the specificity for the detection of CD from 89% to 100% in the jejunum, and from 79% to 100% in the distal ileum $(P < 0.05)^{[53]}$.

Preliminary data has suggested a role for power Doppler imaging in enhancing the diagnostic accuracy of conventional US and SICUS. Power Doppler US allows assessment of bowel wall vascularity, which has been shown to correlate well with disease activity in CD^[54]. It can also aid in distinguishing between inflammatory and fibrotic stenosis^[50].

Overall, SICUS has emerged as an accurate, well tolerated, radiation-free imaging tool for the assessment of small bowel CD. Limitations include inter-observer variability and difficulty interpreting and comparing images retrospectively given that it is a dynamic procedure. The diagnostic accuracy of SICUS is operator dependent and often thought to be dependent on experience. Although, in a 2005 Italian study SICUS performed by a inexperienced sonographer achieved superior diagnostic accuracy for assessing small bowel CD lesions compared to conventional trans-abdominal US performed by an experienced sonographer^[55]. The results of a large multi-centre prospective study comparing MRE with US in CD patients are keenly awaited^[56].

Contrast enhanced ultrasonography

Contrast enhanced ultrasonography (CEUS) is a new technique that involves the administration of an intravenous contrast agent, real-time, during ultrasonography. It allows more accurate evaluation of bowel wall vascularisation. Mural hyper-enhancement following contrast in CEUS has been shown to correlate well with bowel inflammation and allows grading of CD activity^[57,58]. CEUS also has the potential additional benefit of better distinguishing between inflammatory and fibro-stenotic lesions, which can be difficult with conventional ultrasound^[58]. CEUS does not require oral preparation, therefore it is well tolerated by patients and can be repeatedly performed to monitor disease activity. Limitations include the need for specific software, and increased procedure time.



Current studies suggest a role for CEUS in monitoring treatment response in CD, but further prospective studies are required to quantify how well CEUS correlates with endoscopic changes and SICUS^[57].

CONCLUSION

Increased awareness of the cumulative exposure of IBD patients to diagnostic medical radiation is warranted, particularly given the potential for an increased risk of radiation-induced malignancy in patients exposed at a younger age. Creation of radiation diaries is a useful consideration to log total radiation exposures. MRI and SICUS are alternative, radiation-free imaging modalities, with proven diagnostic accuracy, and should be routinely considered for the diagnosis and evaluation of patients with small bowel CD wherever possible. More provision is needed for out-of-hours radiation-free imaging modalities to reduce the need for CT.

REFERENCES

- 1 Loftus EV. Clinical epidemiology of inflammatory bowel disease: Incidence, prevalence, and environmental influences. Gastroenterology 2004; 126: 1504-1517 [PMID: 15168363 DOI: 10.1053/j.gastro.2004.01.063]
- Jess T, Gamborg M, Matzen P, Munkholm P, Sørensen TI. Increased risk of intestinal cancer in Crohn's disease: a meta-analysis of population-based cohort studies. Am J Gastroenterol 2005; 100: 2724-2729 [PMID: 16393226 DOI: 10.1111/j.1572-0241.2005.00287. x1
- 3 Xie J, Itzkowitz SH. Cancer in inflammatory bowel disease. World J Gastroenterol 2008; 14: 378-389 [PMID: 18200660 DOI: 10.3748/wjg.14.378]
- 4 Brenner DJ, Hall EJ. Computed tomography--an increasing source of radiation exposure. N Engl J Med 2007; 357: 2277-2284 [PMID: 18046031 DOI: 10.1056/NEJMra072149]
- Ozasa K, Shimizu Y, Suyama A, Kasagi F, Soda M, Grant EJ, Sakata R, Sugiyama H, Kodama K. Studies of the mortality of atomic bomb survivors, Report 14, 1950-2003: an overview of cancer and noncancer diseases. *Radiat Res* 2012; 177: 229-243 [PMID: 22171960 DOI: 10.1667/RR2629.1]
- Flasar M, Patil S. Radiating disparity in IBD. *Dig Dis Sci* 2014; 59: 504-506 [PMID: 24318801 DOI: 10.1007/s10620-013-2922-4]
- 7 Smith-Bindman R, Lipson J, Marcus R, Kim KP, Mahesh M, Gould R, Berrington de González A, Miglioretti DL. Radiation dose associated with common computed tomography examinations and the associated lifetime attributable risk of cancer. *Arch Intern Med* 2009; 169: 2078-2086 [PMID: 20008690 DOI: 10.1001/archinternmed.2009.427]
- 8 Brenner DJ, Doll R, Goodhead DT, Hall EJ, Land CE, Little JB, Lubin JH, Preston DL, Preston RJ, Puskin JS, Ron E, Sachs RK, Samet JM, Setlow RB, Zaider M. Cancer risks attributable to low doses of ionizing radiation: assessing what we really know. *Proc Natl Acad Sci USA* 2003; 100: 13761-13766 [PMID: 14610281 DOI: 10.1073/pnas.2235592100]
- 9 Radiological Society of North America (RSNA), American college of Radiology (ACR). RadiologyInfo.org. Radiation dose in X-ray and CT exams. Accessed 2015-04. Available from: URL: http:// www.radiologyinfo.org/en/pdf/sfty_xray.pdf
- Mettler FA, Huda W, Yoshizumi TT, Mahesh M. Effective doses in radiology and diagnostic nuclear medicine: a catalog. *Radiology* 2008; 248: 254-263 [PMID: 18566177 DOI: 10.1148/radiol.2481071451]
- 11 Desmond AN, O'Regan K, Curran C, McWilliams S, Fitzgerald

- T, Maher MM, Shanahan F. Crohn's disease: factors associated with exposure to high levels of diagnostic radiation. *Gut* 2008; **57**: 1524-1529 [PMID 18443021 DOI: 10.1136/gut.2008.151415]
- 12 Chatu S, Subramanian V, Pollok RC. Meta-analysis: diagnostic medical radiation exposure in inflammatory bowel disease. *Aliment Pharmacol Ther* 2012; 35: 529-539 [PMID: 22239831 DOI: 10.1111/j.1365-2036.2011.04975.x]
- Estay C, Simian D, Lubascher J, Figueroa C, O'Brien A, Quera R. Ionizing radiation exposure in patients with inflammatory bowel disease: are we overexposing our patients? *J Dig Dis* 2015; 16: 83-89 [PMID: 25420751 DOI: 10.1111/1751-2980.12213]
- 14 Chatu S, Poullis A, Holmes R, Greenhalgh R, Pollok RC. Temporal trends in imaging and associated radiation exposure in inflammatory bowel disease. *Int J Clin Pract* 2013; 67: 1057-1065 [PMID: 24073979 DOI: 10.1111/ijcp.12187]
- Jung YS, Park DI, Kim ER, Kim YH, Lee CK, Lee SH, Kim JH, Chan Huh K, Jung SA, Yoon SM, Song HJ, Boo SJ, Jang HJ, Kim YS, Lee KM, Shin JE. Quantifying exposure to diagnostic radiation and factors associated with exposure to high levels of radiation in Korean patients with inflammatory bowel disease. *Inflamm Bowel Dis* 2013; 19: 1852-1857 [PMID: 23702806 DOI: 10.1097/MIB.0b013e31828c844f]
- 16 Herfarth H, Palmer L. Risk of radiation and choice of imaging. *Dig Dis* 2009; 27: 278-284 [PMID: 19786752 DOI: 10.1159/000228561]
- Butcher RO, Nixon E, Sapundzieski M, Filobbos R, Limdi JK. Radiation exposure in patients with inflammatory bowel disease-primum non nocere? *Scand J Gastroenterol* 2012; 47: 1192-1199 [PMID: 22827741]
- Peloquin JM, Pardi DS, Sandborn WJ, Fletcher JG, McCollough CH, Schueler BA, Kofler JA, Enders FT, Achenbach SJ, Loftus EV. Diagnostic ionizing radiation exposure in a population-based cohort of patients with inflammatory bowel disease. Am J Gastroenterol 2008; 103: 2015-2022 [PMID: 18564113 DOI: 10.1111/j.1572-0241.2008.01920.x]
- Hafeez R, Greenhalgh R, Rajan J, Bloom S, McCartney S, Halligan S, Taylor SA. Use of small bowel imaging for the diagnosis and staging of Crohn's disease--a survey of current UK practice. Br J Radiol 2011; 84: 508-517 [PMID: 21081570 DOI: 10.1259/bjr/65972479]
- 20 Saibeni S, Rondonotti E, Iozzelli A, Spina L, Tontini GE, Cavallaro F, Ciscato C, de Franchis R, Sardanelli F, Vecchi M. Imaging of the small bowel in Crohn's disease: a review of old and new techniques. World J Gastroenterol 2007; 13: 3279-3287 [PMID: 17659666 DOI: 10.3748/wjg.v13.i24.3279]
- 21 Hara AK, Leighton JA, Heigh RI, Sharma VK, Silva AC, De Petris G, Hentz JG, Fleischer DE. Crohn disease of the small bowel: preliminary comparison among CT enterography, capsule endoscopy, small-bowel follow-through, and ileoscopy. *Radiology* 2006; 238: 128-134 [PMID: 16373764 DOI: 10.1148/radiol.2381050296]
- 22 Lee SS, Kim AY, Yang SK, Chung JW, Kim SY, Park SH, Ha HK. Crohn disease of the small bowel: comparison of CT enterography, MR enterography, and small-bowel follow-through as diagnostic techniques. *Radiology* 2009; 251: 751-761 [PMID: 19276325 DOI: 10.1148/radiol.2513081184]
- 23 Council NR. Health Risks from Exposure to Low Levels of Ionizing Radiation: BEIR VII Phase 2. Washington, DC: The National Academies Press, 2006
- Patel B, Mottola J, Sahni VA, Cantisani V, Ertruk M, Friedman S, Bellizzi AM, Marcantonio A, Mortele KJ. MDCT assessment of ulcerative colitis: radiologic analysis with clinical, endoscopic, and pathologic correlation. *Abdom Imaging* 2012; 37: 61-69 [PMID: 21603899 DOI: 10.1007/s00261-011-9741-x]
- 25 Laghi A. Computed tomography colonography in 2014: an update on technique and indications. World J Gastroenterol 2014; 20: 16858-16867 [PMID: 25492999 DOI: 10.3748/wjg.v20.i45.16858]
- 26 Bodily KD, Fletcher JG, Solem CA, Johnson CD, Fidler JL, Barlow JM, Bruesewitz MR, McCollough CH, Sandborn WJ, Loftus EV, Harmsen WS, Crownhart BS. Crohn Disease: mural attenuation and thickness at contrast-enhanced CT Enterography-



- -correlation with endoscopic and histologic findings of inflammation. *Radiology* 2006; **238**: 505-516 [PMID: 16436815 DOI: 10.1148/radiol.2382041159]
- 27 Samuel S, Bruining DH, Loftus EV, Becker B, Fletcher JG, Mandrekar JN, Zinsmeister AR, Sandborn WJ. Endoscopic skipping of the distal terminal ileum in Crohn's disease can lead to negative results from ileocolonoscopy. *Clin Gastroenterol Hepatol* 2012; 10: 1253-1259 [PMID: 22503995 DOI: 10.1016/j.cgh.2012.03.026]
- 28 Johnson KT, Hara AK, Johnson CD. Evaluation of colitis: usefulness of CT enterography technique. *Emerg Radiol* 2009; 16: 277-282 [PMID: 19214608 DOI: 10.1007/s10140-008-0776-4]
- 29 Andersen K, Vogt C, Blondin D, Beck A, Heinen W, Aurich V, Häussinger D, Mödder U, Cohnen M. Multi-detector CT-colonography in inflammatory bowel disease: prospective analysis of CT-findings to high-resolution video colonoscopy. Eur J Radiol 2006; 58: 140-146 [PMID: 16337356 DOI: 10.1016/j.ejrad.2005.11.004]
- 30 Bellini D, Rengo M, De Cecco CN, Iafrate F, Hassan C, Laghi A. Perforation rate in CT colonography: a systematic review of the literature and meta-analysis. *Eur Radiol* 2014; 24: 1487-1496 [PMID: 24816935 DOI: 10.1007/s00330-014-3190-1]
- 31 Govani SM, Guentner AS, Waljee AK, Higgins PD. Risk stratification of emergency department patients with Crohn's disease could reduce computed tomography use by nearly half. Clin Gastroenterol Hepatol 2014; 12: 1702-1707.e3 [PMID: 24642110 DOI: 10.1016/j.cgh.2014.02.036]
- 32 Yarur AJ, Mandalia AB, Dauer RM, Czul F, Deshpande AR, Kerman DH, Abreu MT, Sussman DA. Predictive factors for clinically actionable computed tomography findings in inflammatory bowel disease patients seen in the emergency department with acute gastrointestinal symptoms. *J Crohns Colitis* 2014; 8: 504-512 [PMID: 24275204 DOI: 10.1016/j.crohns.2013.11.003]
- 33 Park MJ, Lim JS. Computed tomography enterography for evaluation of inflammatory bowel disease. *Clin Endosc* 2013; 46: 327-366 [PMID: 23964329 DOI: 10.5946/ce.2013.46.4.327]
- 34 Deepak P, Bruining DH. Radiographical evaluation of ulcerative colitis. *Gastroenterol Rep* (Oxf) 2014; 2: 169-177 [PMID: 24843072 DOI: 10.1093/gastro/gou026]
- 35 Bennink RJ, Peeters M, Rutgeerts P, Mortelmans L. Evaluation of early treatment response and predicting the need for colectomy in active ulcerative colitis with 99mTc-HMPAO white blood cell scintigraphy. J Nucl Med 2004; 45: 1698-1704 [PMID: 15471836]
- 36 Biancone L, Scopinaro F, Ierardi M, Paoluzi P, Marcheggiano A, Di Paolo MC, Porowska B, Colella AC, Pallone F. 99mTc-HMPAO granulocyte scintigraphy in the early detection of postoperative asymptomatic recurrence in Crohn's disease. *Dig Dis Sci* 1997; 42: 1549-1556 [PMID: 9246062 DOI: 10.1023/A:1018843516651]
- 37 Subramanian V, Banerjee A, Beharry N, Farthing MJ, Pollok RC. Determining the proximal extent of ulcerative colitis: white cell scan correlates well with histological assessment. *Aliment Pharmacol Ther* 2007; 25: 441-446 [PMID: 17269999 DOI: 10.1111/j.1365-2036.2006.03222.x]
- 38 Treglia G, Quartuccio N, Sadeghi R, Farchione A, Caldarella C, Bertagna F, Fania P, Cistaro A. Diagnostic performance of Fluorine-18-Fluorodeoxyglucose positron emission tomography in patients with chronic inflammatory bowel disease: a systematic review and a meta-analysis. *J Crohns Colitis* 2013; 7: 345-354 [PMID: 22960135 DOI: 10.1016/j.crohns.2012.08.005]
- 39 Perlman SB, Hall BS, Reichelderfer M. PET/CT imaging of inflammatory bowel disease. Semin Nucl Med 2013; 43: 420-426 [PMID: 24094709 DOI: 10.1053/j.semnuclmed.2013.06.006]
- 40 Horsthuis K, Bipat S, Bennink RJ, Stoker J. Inflammatory bowel disease diagnosed with US, MR, scintigraphy, and CT: metaanalysis of prospective studies. *Radiology* 2008; 247: 64-79 [PMID: 18372465 DOI: 10.1148/radiol.2471070611]
- 41 Panés J, Bouzas R, Chaparro M, García-Sánchez V, Gisbert JP, Martínez de Guereñu B, Mendoza JL, Paredes JM, Quiroga S, Ripollés T, Rimola J. Systematic review: the use of ultrasonography, computed tomography and magnetic resonance

- imaging for the diagnosis, assessment of activity and abdominal complications of Crohn's disease. *Aliment Pharmacol Ther* 2011; **34**: 125-145 [PMID: 21615440 DOI: 10.1111/j.1365-2036.2011.04710. x]
- 42 Amitai MM, Ben-Horin S, Eliakim R, Kopylov U. Magnetic resonance enterography in Crohn's disease: a guide to common imaging manifestations for the IBD physician. *J Crohns Colitis* 2013; 7: 603-615 [PMID: 23122965 DOI: 10.1016/j.crohns.2012.10.005]
- 43 Fiorino G, Bonifacio C, Peyrin-Biroulet L, Minuti F, Repici A, Spinelli A, Fries W, Balzarini L, Montorsi M, Malesci A, Danese S. Prospective comparison of computed tomography enterography and magnetic resonance enterography for assessment of disease activity and complications in ileocolonic Crohn's disease. *Inflamm Bowel Dis* 2011; 17: 1073-1080 [PMID: 21484958 DOI: 10.1002/ibd.21533]
- 44 Qiu Y, Mao R, Chen BL, Li XH, He Y, Zeng ZR, Li ZP, Chen MH. Systematic review with meta-analysis: magnetic resonance enterography vs. computed tomography enterography for evaluating disease activity in small bowel Crohn's disease. *Aliment Pharmacol Ther* 2014; 40: 134-146 [PMID: 24912799 DOI: 10.1111/apt.12815]
- 45 Panes J, Bouhnik Y, Reinisch W, Stoker J, Taylor SA, Baumgart DC, Danese S, Halligan S, Marincek B, Matos C, Peyrin-Biroulet L, Rimola J, Rogler G, van Assche G, Ardizzone S, Ba-Ssalamah A, Bali MA, Bellini D, Biancone L, Castiglione F, Ehehalt R, Grassi R, Kucharzik T, Maccioni F, Maconi G, Magro F, Martín-Comín J, Morana G, Pendsé D, Sebastian S, Signore A, Tolan D, Tielbeek JA, Weishaupt D, Wiarda B, Laghi A. Imaging techniques for assessment of inflammatory bowel disease: joint ECCO and ESGAR evidence-based consensus guidelines. *J Crohns Colitis* 2013; 7: 556-585 [PMID: 23583097 DOI: 10.1016/j.crohns.2013.02.020]
- 46 Schreyer AG, Rath HC, Kikinis R, Völk M, Schölmerich J, Feuerbach S, Rogler G, Seitz J, Herfarth H. Comparison of magnetic resonance imaging colonography with conventional colonoscopy for the assessment of intestinal inflammation in patients with inflammatory bowel disease: a feasibility study. *Gut* 2005; 54: 250-256 [PMID: 15647190 DOI: 10.1136/gut.2003.037390]
- 47 Ajaj WM, Lauenstein TC, Pelster G, Gerken G, Ruehm SG, Debatin JF, Goehde SC. Magnetic resonance colonography for the detection of inflammatory diseases of the large bowel: quantifying the inflammatory activity. *Gut* 2005; 54: 257-263 [PMID: 15647191 DOI: 10.1136/gut.2003.037085]
- 48 Oussalah A, Laurent V, Bruot O, Bressenot A, Bigard MA, Régent D, Peyrin-Biroulet L. Diffusion-weighted magnetic resonance without bowel preparation for detecting colonic inflammation in inflammatory bowel disease. *Gut* 2010; 59: 1056-1065 [PMID: 20525970 DOI: 10.1136/gut.2009.197665]
- 49 Parente F, Greco S, Molteni M, Anderloni A, Sampietro GM, Danelli PG, Bianco R, Gallus S, Bianchi Porro G. Oral contrast enhanced bowel ultrasonography in the assessment of small intestine Crohn's disease. A prospective comparison with conventional ultrasound, x ray studies, and ileocolonoscopy. *Gut* 2004; 53: 1652-1657 [PMID: 15479688 DOI: 10.1136/gut.2004.041038]
- 50 Chatu S, Pilcher J, Saxena SK, Fry DH, Pollok RC. Diagnostic accuracy of small intestine ultrasonography using an oral contrast agent in Crohn's disease: comparative study from the UK. Clin Radiol 2012; 67: 553-559 [PMID: 22212635 DOI: 10.1016/j.crad.2011.11.005]
- 51 Pallotta N, Vincoli G, Montesani C, Chirletti P, Pronio A, Caronna R, Ciccantelli B, Romeo E, Marcheggiano A, Corazziari E. Small intestine contrast ultrasonography (SICUS) for the detection of small bowel complications in crohn's disease: a prospective comparative study versus intraoperative findings. *Inflamm Bowel Dis* 2012; 18: 74-84 [PMID: 21438095 DOI: 10.1002/ibd.21678]
- Kumar S, Hakim A, Alexakis C, Chhaya V, Tzias D, Pilcher J, Vlahos J, Pollok R. Small intestinal contrast ultrasonography for the detection of small bowel complications in Crohn's disease: correlation with intraoperative findings and magnetic resonance enterography. *J Gastroenterol Hepatol* 2015; 30: 86-91 [PMID: 25168482 DOI: 10.1111/jgh.12724]
- 53 Aloi M, Di Nardo G, Romano G, Casciani E, Civitelli F, Oliva S, Viola F, Maccioni F, Gualdi G, Cucchiara S. Magnetic resonance



- enterography, small-intestine contrast US, and capsule endoscopy to evaluate the small bowel in pediatric Crohn's disease: a prospective, blinded, comparison study. *Gastrointest Endosc* 2015; 81: 420-427 [PMID: 25115363 DOI: 10.1016/j.gie.2014.07.009]
- 54 Drews BH, Barth TF, Hänle MM, Akinli AS, Mason RA, Muche R, Thiel R, Pauls S, Klaus J, von Boyen G, Kratzer W. Comparison of sonographically measured bowel wall vascularity, histology, and disease activity in Crohn's disease. *Eur Radiol* 2009; 19: 1379-1386 [PMID: 19184036 DOI: 10.1007/s00330-008-1290-5]
- 55 Calabrese E, La Seta F, Buccellato A, Virdone R, Pallotta N, Corazziari E, Cottone M. Crohn's disease: a comparative prospective study of transabdominal ultrasonography, small intestine contrast ultrasonography, and small bowel enema. *Inflamm Bowel Dis* 2005; 11: 139-145 [PMID: 15677907 DOI: 10.1097/000 54725-200502000-00007]
- 56 Taylor S, Mallett S, Bhatnagar G, Bloom S, Gupta A, Halligan S, Hamlin J, Hart A, Higginson A, Jacobs I, McCartney S, Morris S, Muirhead N, Murray C, Punwani S, Rodriguez-Justo M, Slater A, Travis S, Tolan D, Windsor A, Wylie P, Zealley I. METRIC (MREnterography or ulTRasound in Crohn's disease): a study protocol for a multicentre, non-randomised, single-arm, prospective comparison study of magnetic resonance enterography and small bowel ultrasound compared to a reference standard in those aged 16 and over. BMC Gastroenterol 2014; 14: 142 [PMID: 25110044 DOI: 10.1186/1471-230X-14-142]
- 57 Ripollés T, Martínez-Pérez MJ, Blanc E, Delgado F, Vizuete J, Paredes JM, Vilar J. Contrast-enhanced ultrasound (CEUS) in Crohn's disease: technique, image interpretation and clinical applications. *Insights Imaging* 2011; 2: 639-652 [PMID: 22347983 DOI: 10.1007/s13244-011-0124-1]
- Quaia E. Contrast-enhanced ultrasound of the small bowel in Crohn's disease. *Abdom Imaging* 2013; 38: 1005-1013 [PMID: 23728306 DOI: 10.1007/s00261-013-0014-8]
- Newnham E, Hawkes E, Surender A, James SL, Gearry R, Gibson PR. Quantifying exposure to diagnostic medical radiation in patients with inflammatory bowel disease: are we contributing to malignancy? *Aliment Pharmacol Ther* 2007; 26: 1019-1024 [PMID: 17877508 DOI: 10.1111/j.1365-2036.2007.03449.x]
- 60 Levi Z, Fraser E, Krongrad R, Hazazi R, benjaminov O, meyerovitch J, Tal OB, Choen A, Niv Y, Fraser G. Factors associated with radiation exposure in patients with inflammatory bowel disease. Aliment Pharmacol Ther 2009; 30: 1128-1136 [PMID: 19899197]
- 61 Palmer L, Herfarth H, Porter CQ, Fordham LA, Sandler RS, Kappelman MD. Diagnostic ionizing radiation exposure in a population-based sample of children with inflammatory bowel diseases. Am J Gastroenterol 2009; 104: 2816-2823 [PMID: 19690524 DOI: 10.1038/ajg.2009.480]
- 62 Kroeker KI, Lam S, Birchall I, Fedorak RN. Patients with IBD

- are exposed to high levels of ionizing radiation through CT scan diagnostic imaging: a five-year study. *J Clin Gastroenterol* 2011; **45**: 34-39 [PMID: 20679907 DOI: 10.1097/MCG.0b013e3181e5d1c5]
- 63 Fuchs Y, Markowitz J, Weinstein T, Kohn N, Choi-Rosen J, Levine J. Pediatric inflammatory bowel disease and imagingrelated radiation: are we increasing the likelihood of malignancy? J Pediatr Gastroenterol Nutr 2011; 52: 280-285 [PMID: 21297507 DOI: 10.1097/MPG.0b013e3181f57177]
- 64 Sauer CG, Kugathasan S, Martin DR, Applegate KE. Medical radiation exposure in children with inflammatory bowel disease estimates high cumulative doses. *Inflamm Bowel Dis* 2011; 17: 2326-2332 [PMID: 21987300 DOI: 10.1002/ibd.21626]
- 65 Huang JS, Tobin A, Harvey L, Nelson TR. Diagnostic medical radiation in pediatric patients with inflammatory bowel disease. J Pediatr Gastroenterol Nutr 2011; 53: 502-506 [PMID: 22020539 DOI: 10.1097/MPG.0b013e31820d5d84]
- 66 Low RN, Francis IR, Politoske D, Bennett M. Crohn's disease evaluation: comparison of contrast-enhanced MR imaging and single-phase helical CT scanning. *J Magn Reson Imaging* 2000; 11: 127-135 [PMID: 10713944]
- 67 Maconi G, Sampietro GM, Parente F, Pompili G, Russo A, Cristaldi M, Arborio G, Ardizzone S, Matacena G, Taschieri AM, Bianchi Porro G. Contrast radiology, computed tomography and ultrasonography in detecting internal fistulas and intra-abdominal abscesses in Crohn's disease: a prospective comparative study. Am J Gastroenterol 2003; 98: 1545-1555 [PMID: 12873576]
- 68 Siddiki HA, Fidler JL, Fletcher JG, Burton SS, Huprich JE, Hough DM, Johnson CD, Bruining DH, Loftus EV, Sandborn WJ, Pardi DS, Mandrekar JN. Prospective comparison of state-of-the-art MR enterography and CT enterography in small-bowel Crohn's disease. AJR Am J Roentgenol 2009; 193: 113-121 [PMID: 19542402 DOI: 10.2214/AJR.08.2027]
- 69 Ippolito D, Invernizzi F, Galimberti S, Panelli MR, Sironi S. MR enterography with polyethylene glycol as oral contrast medium in the follow-up of patients with Crohn disease: comparison with CT enterography. *Abdom Imaging* 2010; 35: 563-570 [PMID: 19582502 DOI: 10.1007/s00261-009-9557-0]
- 70 Schreyer AG, Hoffstetter P, Daneschnejad M, Jung EM, Pawlik M, Friedrich C, Fellner C, Strauch U, Klebl F, Herfarth H, Zorger N. Comparison of conventional abdominal CT with MR-enterography in patients with active Crohn's disease and acute abdominal pain. Acad Radiol 2010; 17: 352-357 [PMID: 20152727 DOI: 10.1016/j.acra.2009.10.023]
- 71 Jensen MD, Kjeldsen J, Rafaelsen SR, Nathan T. Diagnostic accuracies of MR enterography and CT enterography in symptomatic Crohn's disease. Scand J Gastroenterol 2011; 46: 1449-1457 [PMID: 21905974 DOI: 10.3109/00365521.2011.6139 47]

P- Reviewer: Ierardi E, Tandon R S- Editor: Gong ZM L- Editor: A E- Editor: Liu XM

