# Accepted Manuscript

Oesophageal pleural fistula presenting with *Parvimonas micra* infection causing cervical and brain abscesses

Anan Shtaya, Helmut Schuster, Peter Riley, Kathryn Harris, Samantha Hettige

PII: S1075-9964(17)30130-0

DOI: 10.1016/j.anaerobe.2017.06.012

Reference: YANAE 1761

To appear in: Anaerobe

Received Date: 27 January 2017

Revised Date: 18 June 2017

Accepted Date: 21 June 2017

Please cite this article as: Shtaya A, Schuster H, Riley P, Harris K, Hettige S, Oesophageal pleural fistula presenting with *Parvimonas micra* infection causing cervical and brain abscesses, *Anaerobe* (2017), doi: 10.1016/j.anaerobe.2017.06.012.

This is a PDF file of an unedited manuscript that has been accepted for publication. As a service to our customers we are providing this early version of the manuscript. The manuscript will undergo copyediting, typesetting, and review of the resulting proof before it is published in its final form. Please note that during the production process errors may be discovered which could affect the content, and all legal disclaimers that apply to the journal pertain.



- 1 Oesophageal pleural fistula presenting with *Parvimonas micra* infection causing cervical
- 2 and brain abscesses
- 3 Anan Shtaya MD, MRCS, PhD<sup>1</sup>, Helmut Schuster FRCP, FRCPath, MSc, DTMH<sup>2</sup>, Peter
- 4 Riley MD FRCPath<sup>3</sup>, Kathryn Harris PhD<sup>4</sup> & Samantha Hettige FRCS (SN), MA(Hons)<sup>1</sup>
- <sup>5</sup> <sup>1</sup>Academic Neurosurgery Unit, St George's, University of London, London, UK
- <sup>6</sup> <sup>2</sup>Department of Microbiology, University Hospitals Southampton, Southampton, UK
- <sup>3</sup>Department of Microbiology, St George's University Hospitals NHS Foundation Trust,
- 8 London, UK
- <sup>9</sup> <sup>4</sup>Department of Microbiology, Virology and Infection Prevention and Control, Great Ormond
- 10 Street Hospital NHS Foundation Trust, London, UK
- 11 Corresponding Author:
- 12 Anan Shtaya
- 13 Atkinson Morley Neurosurgery Centre
- 14 St George's University of London
- 15 London
- 16 SW17 ORE
- 17 UK
- 18 E-mail <u>ashtaya@sgul.ac.uk</u>.
- 19 Title word count: 13
- 20 Number of figures: 3
- 21 Number of references: 23
- 22 Manuscript Word count: 1515
- 23 Conflict of interest
- 24 All authors have none to declare.
- 25 Funding: This paper was completed without dedicated funding.

#### 26 Abstract

*Parvimonas micra (P. micra)* infections causing spinal cord compression are extremely rare.
We report an occult oesophageal pleural fistula presenting with spinal epidural and brain
abscesses resulting in severe neurological deficits caused by *P. micra*. Molecular detection
proved to be instrumental in identifying the causative pathogen. Essential management with
decompression, drainage, antibiotics and fistula repair lead to a good outcome.

#### 32 Key Words

33 Parvimonas micra, abscess, spinal cord, fistula.

#### 34 Introduction

Epidural abscesses are uncommon spinal infections. The cervical spine is the least common 35 site in the neuraxis harbouring such infections and can be limb and/or life threatening [1]. 36 37 They often occur in high risk patients with HIV infection, intravenous drug abusers, diabetics, chronic renal failure patients and patients with malignancies [2]. Haematogenous 38 spread from a distant focus is the usual mechanism of infection; however, contiguous 39 dissemination is another possibility [3]. The main pathogen in spinal infections is 40 Staphylococcus aureus, followed by coagulase-negative Staphylococci, and Streptococci; 41 however anaerobic bacteria are relatively unusual pathogens [3]. P. micra is an anaerobic 42 Gram-positive coccus [4] belonging to the common microflora of the oral cavity and 43 gastrointestinal tract. It has been formerly known as Micromonas micros and 44 45 Peptostreptococcus micros and was rarely implicated in spinal infections; however, a few cases have been reported in literature [5-12] including an intra-orbital and para-spinal 46 infection [13]. 47

We describe an unusual presentation of *P. micra* infection causing a cervical epidural abscess
with spinal cord compression and neurological deficits along with multiple small intracranial
abscesses in a patient with undiagnosed oesophageal pleural fistula. Urgent surgical

decompression, drainage of the epidural abscess, prolonged appropriate antibiotic regime and
repair of the fistula improved the patient's outcome.

#### 53 Case Report

A 65-year-old asthmatic male presented with a 1-week history of diarrhoea and vomiting, general weakness complained of neck pain 2 days prior to his presentation and developed a lower limb weakness a day before admission. His past medical history included a right pleurodesis and pleurectomy aged 17 for a recurrent pneumothorax.

His admission temperature was 38.9° C. His initial white blood cell count (WBC) was 58 1520/mm<sup>3</sup> (Neutrophils 1310/mm<sup>3</sup>) and C-reactive protein (CRP) was 279 mg/dL. His 59 symptoms progressed to include numbness, pins and needles in his lower and upper limbs, 60 severe bilateral lower limb weakness (MRC grade 2-3), upper limb weakness (MRC grade 3-61 4) and urinary retention requiring catheterisation. CT scan at the referring hospital revealed a 62 contrast enhancing epidural cervical collection consistent with an epidural abscess (Figure 1 63 A&B). Intravenous (IV) ceftriaxone (2 g) and dexamethasone (8 mg) were administered 64 immediately before transferring the patient to our neurosurgery unit. A neuraxis MRI 65 revealed an extensive dorsal cervical epidural abscess with cord compression (Figure 1 C&D) 66 and cerebral micro-abscesses in the posterior right cingulate cortex (Figure 2 A) with a tiny 67 pocket of restricted diffusion and an infective focus in right corona radiata (Figure 2 B) as 68 well as in the posterior left periventricular white matter. He underwent emergency cervical 69 laminectomies (C3-7) and drainage of the epidural pus. The brain abscesses were small 70 enough to be treated conservatively. Blood and pus samples were culture negative; gram-71 staining of the epidural pus showed large numbers of neutrophils, but no organisms were 72 seen, therefore, a pus sample was sent to Great Ormond Street Hospital (GOSH) where 73 broad-range 16S rDNA PCR analysis was performed as previously described [14, 15]. The 74 pus sample was strongly positive in this assay and analysis of the resulting 320 base-pair 75

76 amplicon, that includes variable regions 1 and 2 of the 16S rRNA gene, was performed by BLAST searching against the Genbank database (https://blast.ncbi.nlm.nih.gov). The most 77 closest related sequences were the 16S rDNA sequences from two Parvimonas micra type 78 79 strains, with 99% sequence identity (Genbank accession numbers CP009761.1 and NR\_114338.1). This method is currently part of the routine clinical microbiology service at 80 GOSH for the diagnosis of culture-negative infections [16]. The patient was started on a 6 81 weeks course of IV ceftriaxone (2 g twice a day) and metronidazole (500 mg three times a 82 day) initially which was extended to 12 weeks. Both antibiotics commenced in operating 83 theatre just after draining the pus. Follow up brain imaging revealed the cerebral abscesses 84 diminishing. An oral regime of antibiotics was not commenced after 6 weeks due to the 85 surgical repair of the oesophageal-pleural fistula; therefore, he was continued on IV 86 antibiotics for 12 weeks. Hepatitis B/C, HIV 1/2, and TB tests were negative. Transthoracic 87 echocardiography was normal. Maxillofacial examination did not reveal any dental/sinus 88 source of infection. Initial local CT was suspicious of right upper lobe lesion therefore; a 89 contrast enhanced acquisition CT thorax with multi-planar reformats was performed and 90 revealed a thick walled right-sided upper zone pleural based collection, which contains an air-91 fluid level (Figure 3 A, B, C). Within the superior mediastinum, the oesophagus was 92 distended with air and there was a suspicion of a communication via a right outpouching to 93 the pleural collection. Furthermore, a barium swallow demonstrated right-sided oesophageal-94 pleural fistula (Figure 3 D). The patient's inflammatory markers returned to normal levels, he 95 continued to improve clinically with normal limb power and sensation on discharge followed 96 by his fistula repair in a specialised centre 6 weeks after the initial presentation. 97

### 98 Discussion

*P. micra*, originally Peptostreptococcus micros but was reclassified and gained its name
recently [17], is a strongly proteolytic anaerobic species that is increasingly known as an

101 important pathogen in oral infections, particularly periodontitis, and mixed anaerobic deeporgan abscesses [18]. Spinal infections are uncommon and only represent about 2-4% of bone 102 infections [1]. Spondylodiscitis caused by anaerobic bacteria remain a rare subgroup and 103 104 represent only 3-4% of all bacteria isolated from such infections [6, 10]. We report a life threatening but treatable cervical epidural abscess and concurrent brain abscesses, in an 105 otherwise healthy individual. The cause of this infection is a rare anaerobic microorganism in 106 a patient with underlying oesophageal pleural fistula. P. micra has been described in a few 107 case reports of mostly spondylodiscitis alone or rarely with associated epidural abscess [5, 6, 108 8-11, 19]. Our patient clinical presentation was different from the previously reported cases 109 and was not associated with spondylodiscitis as in the reported cases to date. Furthermore, the 110 development of neurological symptoms and subsequent deterioration occurred in a matter of 111 days. However, in agreement with the literature, he presented with an inflammatory 112 syndrome and deterioration in health [8]. Given that P. micra is an oral cavity and 113 gastrointestinal tract microflora [4], the most likely source for the *P. micra* infection causing 114 the cervical epidural abscess in our case is the undiagnosed oesophageal pleural fistula. 115 However, the brain abscesses are likely caused by haematogenous spread and this theory is 116 supported by a previous report of meningitis, at least in part, due to *P. micra* infection [11]. 117 To our knowledge, P. micra resulting in brain abscess is extremely rare which has been 118 described only in one case and in combination with a streptococcal orbital infection [20]. An 119 oesophageal pleural fistula is an uncommon condition and can be caused by instrumentation, 120 malignancy, surgery or a post-pneumectomy complication [21]. Our patient underwent a 121 pleurectomy four decades ago and this is likely the cause of his fistula. Importantly, these 122 fistulae are associated with high morbidity and mortality because of ensuing empyema and 123 nutritional debilitation [22]. Given the previous, we suspect that morbidity is higher and 124 prognosis is worse in a patient with such fistula accompanied with spinal and cranial 125

126 infections causing severe neurological deficits. However, we can report a steady improvement after cervical decompression, abscess drainage and antibiotic treatment in 127 accordance with previously proposed recent treatment strategies [7]. P. micra as an anaerobic 128 organism causing epidural abscesses and/or other infections may be difficult to culture [23]. 129 Pus and blood cultures were negative in our case. In addition to the usual difficulties in 130 isolating *P. micra*, our patient received a pre-operative dose of ceftriaxone and this may have 131 had an impact on the culture results. The diagnosis of epidural abscess caused by P. micra 132 was only possible by performing broad-range 16S rDNA PCR and sequencing [16]. This 133 method has recently played an important role in the accurate identification of bacterial 134 isolates and the discovery of novel bacteria in clinical settings when the conventional culture 135 methods failed to identify the pathogen [14, 15, 23]. Therefore, we believe 16S rDNA PCR 136 and sequencing is essential method for bacterial pathogen detection and identification for 137 patients who had received antibiotics prior to obtaining pus samples. Our patient received 138 metronidazole and ceftriaxone (due to intracranial involvement) with a planned 6 weeks 139 course of intravenous antibiotics however; this was extended to 12 weeks due to the surgical 140 repair of the fistula. Immediate neurological improvement was noted and the patient 141 continued to improve and walked out of the department after 3 weeks to his local hospital to 142 continue IV antibiotics and definitive gastroenterology treatment. A trial of conservative 143 management (nasogastric feed only) failed to obliterate the fistula and surgical repair 6 weeks 144 after his initial presentation was required. 145

In conclusion, this is the first confirmed case of a severe *P. micra* infection causing a cervical epidural abscess with brain abscesses but without spondylodiscitis, secondary to an oesophageal pleural fistula. The present report indicates that molecular technologies namely 16S rDNA PCR and sequencing have a proven and instrumental role in identifying the causative bacterial pathogen particularly when diagnostic samples can only be obtained after

commencement of antibiotic therapy. Prompt decompression and drainage of the abscess
causing neurological deficit with diagnosis and treatment of the source resulted in desirable
outcome.

154 **References** 

155 [1] C.Y. Chuo, Y.C. Fu, Y.M. Lu, J.C. Chen, W.J. Shen, C.H. Yang, et al. Spinal infection in 156 intravenous drug abusers. J Spinal Disord Tech 20 (2007) 324-8.

157 [2] J.H. Liou, Y.J. Su. Unusual cervical spine epidural abscess. Am J Emerg Med 33 (2015) 1543
158 e1-2.

159 [3] T. Gouliouris, S.H. Aliyu, N.M. Brown. Spondylodiscitis: update on diagnosis and
160 management. J Antimicrob Chemother 65 Suppl 3 (2010) iii11-24.

161 [4] E.C. Murphy, I.M. Frick. Gram-positive anaerobic cocci--commensals and opportunistic
162 pathogens. FEMS Microbiol Rev 37 (2013) 520-53.

A. Sugawara, D. Ishigaki, T. Isu, K. Ogasawara. [Intramedullary Abscess of the Cervical Spinal
 Cord Caused by Advanced Periodontitis:Case Report]. No Shinkei Geka 44 (2016) 685-9.

165 [6] B. Pilmis, J. Israel, A. Le Monnier, A. Mizrahi. Spondylodiscitis due to anaerobic bacteria
166 about a case of Parvimonas micra infection. Anaerobe 34 (2015) 156-7.

167 [7] I.A. George, A. Pande, S. Parsaei. Delayed infection with Parvimonas micra following spinal
168 instrumentation. Anaerobe 35 (2015) 102-4.

169 [8] M. Gahier, C. Cozic, S. Bourdon, T. Guimard, G. Cormier. Spinal infections caused by
170 Parvimonas micra. Med Mal Infect 45 (2015) 397-8.

S. Endo, T. Nemoto, H. Yano, R. Kakuta, H. Kanamori, S. Inomata, et al. First confirmed case
of spondylodiscitis with epidural abscess caused by Parvimonas micra. J Infect Chemother 21 (2015)
828-30.

H. Uemura, K. Hayakawa, K. Shimada, M. Tojo, M. Nagamatsu, T. Miyoshi-Akiyama, et al.
Parvimonas micra as a causative organism of spondylodiscitis: a report of two cases and a literature
review. Int J Infect Dis 23 (2014) 53-5.

Intensive Care Med 30 (2004) 1695.
Intensive Care Med 30 (2004) 1695.

180 [12] K.S. Leder, T.F. Barlam. A case of paraspinal abscess and diskitis due to Peptostreptococcus
181 micros. Clin Infect Dis 30 (2000) 622-3.

[13] J.J. de Vries, N.L. Arents, W.L. Manson. Campylobacter species isolated from extra-orointestinal abscesses: a report of four cases and literature review. Eur J Clin Microbiol Infect Dis 27
(2008) 1119-23.

[14] K.A. Harris, J.C. Hartley. Development of broad-range 16S rDNA PCR for use in the routine
diagnostic clinical microbiology service. J Med Microbiol 52 (2003) 685-91.

[15] K.A. Harris, T. Yam, S. Jalili, O.M. Williams, K. Alshafi, T. Gouliouris, et al. Service evaluation
to establish the sensitivity, specificity and additional value of broad-range 16S rDNA PCR for the
diagnosis of infective endocarditis from resected endocardial material in patients from eight UK and
Ireland hospitals. Eur J Clin Microbiol Infect Dis 33 (2014) 2061-6.

191 [16] A. Patel, K.A. Harris, F. Fitzgerald. What is broad-range 16S rDNA PCR? Arch Dis Child Educ
192 Pract Ed (2017).

[17] B.J. Tindall, J.P. Euzeby. Proposal of Parvimonas gen. nov. and Quatrionicoccus gen. nov. as
 replacements for the illegitimate, prokaryotic, generic names Micromonas Murdoch and Shah 2000

and Quadricoccus Maszenan et al. 2002, respectively. Int J Syst Evol Microbiol 56 (2006) 2711-3.

196 [18] D.A. Murdoch. Gram-positive anaerobic cocci. Clin Microbiol Rev 11 (1998) 81-120.

197 [19] T. Fraisse, J.P. Lavigne, C. Lechiche, J.L. Leroux, A. Sotto. Spondylodiscitis due to
198 Peptostreptococcus spp: a case report. Joint Bone Spine 76 (2009) 104-5.

199 [20] K. Dalke, P. Sawicki, P. Burduk, H. Kazmierczak. [Multiple complications of acute unilateral
200 rhinosinusitis--a case report]. Otolaryngol Pol 65 (2011) 228-32.

201	[21] P.S	. Liu, M.S. Levine, D.A	. Torigian.	Esophagople	eural fistula	secondary t	to esophagea	l wall
202	ballooning	and thinning after pne	umonector	my: findings o	on chest CT	and esophag	gography. AJR	Am J
203	Roentgeno	l 186 (2006) 1627-9.						

204 [22] S. Vyas, M. Prakash, L. Kaman, N. Bhardwaj, N. Khandelwal. Spontaneous esophageal-pleural
205 fistula. Lung India 28 (2011) 300-2.

206 [23] P.C. Woo, S.K. Lau, J.L. Teng, H. Tse, K.Y. Yuen. Then and now: use of 16S rDNA gene 207 sequencing for bacterial identification and discovery of novel bacteria in clinical microbiology 208 laboratories. Clin Microbiol Infect 14 (2008) 908-34.

209

#### 210 Figure Legends

Figure 1 Pre-operative images. A Post contrast sagittal CT image reveals an epidural enhanced collection between C2-6 (arrow). B Post contrast axial CT image at C4 level showing the epidural abscess (arrow). C Post GAD T1W sagittal image demonstrating an enhanced epidural abscess extending from C2 to T1 (arrow). D Post GAD axial T1W image at C4 revealing the enhanced epidural abscess with spinal cord compression (arrow).

Figure 2 MRI Brain. A Post GAD axial T1W image demonstrating a small rounded thick
walled lesion centred on the posterior right cingulate cortex (arrow). B Post GAD axial T1W
image showing a smaller enhancing lesion in the right corona radiata (arrow).

Figure 3 Contrast enhanced acquisition CT thorax with multi-planar reformats. Post contrast
A axial CT, B coronal CT and C Sagittal CT demonstrating a right-sided thick-walled pleural
collection with an air fluid level and a probable fistulous communication with the oesophagus
(arrows). D A barium swallow revealing the oesophageal pleural fistula (arrow).

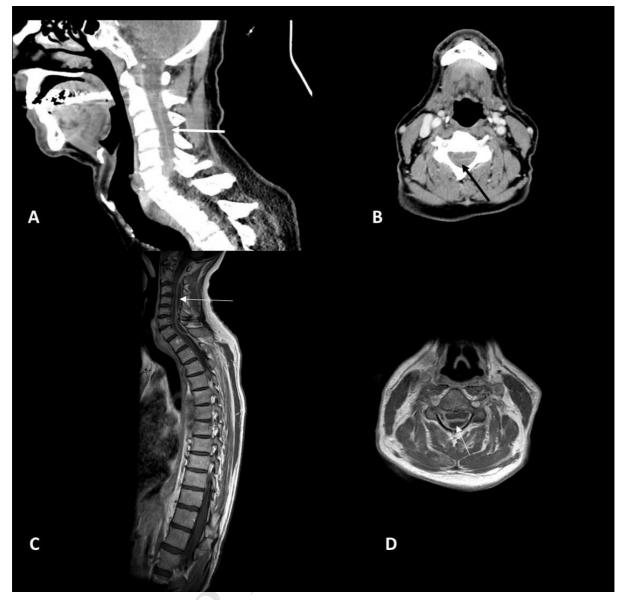



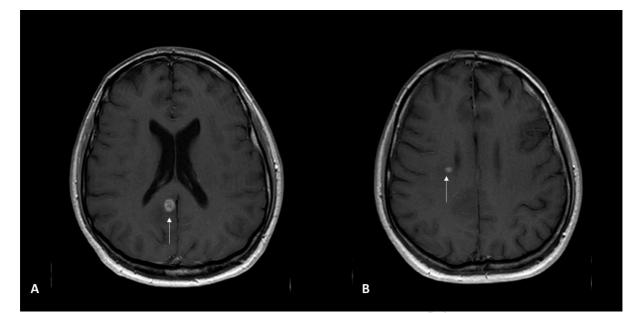

A AND AND A AND A

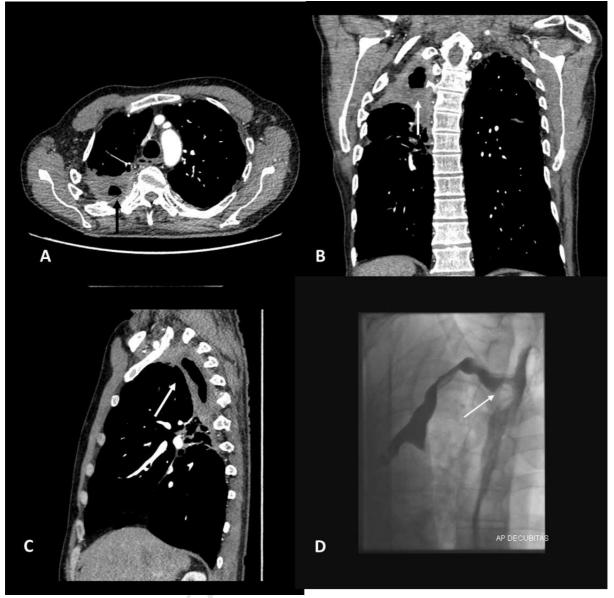

Highlights:

- *P. micra* causing serious spinal epidural and brain abscesses.
- Broad-range 16S rDNA PCR analysis is an essential diagnostic tool.
- Oesophageal pleural fistula as infection route.

A ALANA ALANA